cambridge.org/cty

# **Original Article**

**Cite this article:** Sobczak-Budlewska K, Łubisz M, Moll M, Moszura T, Moll JA, Korabiewska-Pluta S, Moll JJ, and Michalak KW (2023) 30 years' experience with the arterial switch operation: risk of pulmonary stenosis and its impact on post-operative prognosis. *Cardiology in the Young* **33**: 1550–1555. doi: 10.1017/S1047951122002670

Received: 14 June 2022 Revised: 28 July 2022 Accepted: 29 July 2022 First published online: 30 August 2022

#### Keywords:

Arterial switch operation; catheter reintervention; outcome; pulmonary stenosis; reoperation; transposition of the great arteries

#### Author for correspondence:

Katarzyna Sobczak-Budlewska, Department of Cardiology, Polish Mother's Memorial Hospital Research Institute, Lodz, Poland. Tel: 48607837552.

E-mail: katarzyna88sobczak@gmail.com

© The Author(s), 2022. Published by Cambridge University Press.



# 30 years' experience with the arterial switch operation: risk of pulmonary stenosis and its impact on post-operative prognosis

Katarzyna Sobczak-Budlewska<sup>1</sup><sup>(1)</sup>, Monika Łubisz<sup>1</sup>, Maciej Moll<sup>2</sup>, Tomasz Moszura<sup>1</sup>, Jadwiga A. Moll<sup>2</sup>, Sara Korabiewska-Pluta<sup>1</sup>, Jacek J. Moll<sup>2</sup> and

Krzysztof W. Michalak<sup>3</sup>

<sup>1</sup>Department of Cardiology, Polish Mother's Memorial Hospital Research Institute, Lodz, Poland; <sup>2</sup>Department of Cardiac Surgery, Polish Mother's Memorial Hospital Research Institute, Lodz, Poland and <sup>3</sup>Department of Didactics in Paediatrics Medical University of Lodz, Lodz, Poland

#### Abstract

Pulmonary stenosis is one of the most common complications in patients with transposition of the great arteries after the arterial switch operation. The reason for this is multifactorial and related to the anterior shift of the pulmonary trunk during the LeCompte manoeuvre, the complex suture line required to fill the gaps after harvesting the coronary arteries, and the need for patch implantation to maintain a tensionless anastomosis.

We reviewed all patients with transposition of the great arteries operated on at our institute between 1991 and 2020 to establish the frequency of pulmonary stenosis during post-operative follow-up, reinterventions, and reoperations related to pulmonary stenosis and its potential risk factors.

During the analysed period, we performed 848 arterial switch operations for simple and complex cases of transposition of the great arteries. The overall early mortality was 6.96%, and the late mortality was 2.53%. Among all study groups, 243 (28.66%) patients developed mild pulmonary stenosis, 43 patients (5.07%) developed moderate, and 45 patients (5.31%) developed severe pulmonary stenosis. During follow-up, 21 patients required interventions related to pulmonary stenosis. Pulmonary reconstruction with patches, aortic arch anomalies, and ventricular septal defects associated with transposition of the great arteries were significant risk factors. Nine patients required reoperation because of pulmonary artery stenosis with patch reconstruction of the pulmonary artery, aortic arch anomalies, and aortic cross-clamping time, increasing the risk of reoperation.

Pulmonary stenosis in patients with transposition of the great arteries after the arterial switch operation is a common complication. If significant, it occurs early after surgery and is the most frequent reason for post-operative interventions and reoperations.

Pulmonary stenosis is one of the most frequent complications in patients with transposition of the great arteries after the arterial switch operation. It is also reported to be the most frequent reason for post-operative transcatheter interventions and reoperations.<sup>1–3</sup> Pulmonary reconstruction during the arterial switch operation creates a new, complex anatomy with a crown-like shaped suture line, ranging from the apex of neopulmonary leaflets to the sinotubular junction. In addition, after the LeCompte manoeuvre, the pulmonary artery susceptible to multi-level stenosis, starting from the lower part of the valve, deep in the commissures, and ending at the proximal pulmonary branches, which are usually stretched and narrowed by the ascending aorta just above the level of the aortic sinotubular junction.

The aim of this study was to evaluate the frequency of pulmonary stenosis after the ASO, its development during post-operative follow-up, and potential risk factors. We assessed the need for post-operative transcatheter interventions and reoperations related to pulmonary stenosis and the impact of significant pulmonary stenosis on survival.

#### Material and methods

#### Study group

All patients with transposition of the great arteries who underwent an arterial switch operation in the Cardiac Surgery Department of the Polish Mother's Memorial Hospital between 1991 and 2020 were included in this study. We included both simple and complex cases where transposition of the great arteries was associated with additional heart defects – most frequently



ventricular septal defect, aortic arch anomalies (AAA), coronary anomalies, and the Taussig-Bing anomaly.

All patients' data were retrospectively reviewed: operation details (including a detailed graphic presentation of aortic and pulmonary valve relations and the coronary anatomy), postoperative course, and information from both ambulatory and clinical post-operative follow-up control visits. All catheter interventions and surgical procedures conducted for patients with transposition of the great arteries after the arterial switch operation were checked to determine whether they were related to pulmonary stenosis.

Echocardiographic protocols were checked, and the maximal continuous wave flow in the pulmonary artery was assessed. Usually, the best acoustic window for evaluating pulmonary flow parallel to the ultrasound beam is the subcostal view or modified apical view. A pulmonary artery with a maximum flow speed below 2 m/s was considered normal and without stenosis. Pulmonary stenosis was assessed as follows:

- mild flow speed between 2 and 3 m/s (pressure gradient between 16 and 36 mmHg)
- moderate flow speed between 3 and 4 m/s (pressure gradient over 36 and below 64 mmHg)
- Ssevere flow speed over 4 m/s (pressure gradient over 64 mmHg)

#### Surgical technique

All arterial switch operations were performed by the team led by JJM, with his own modifications. Initially, the punch technique was used for the coronary transfer, but since 1996, the trap door technique has been introduced and adapted for all coronary transplantations in all possible anatomic setups. Direct pulmonary anastomosis without any patch is a procedure of choice in our centre. To make it possible, some modifications were introduced —the aorta is cut-off high above the valve, and the pulmonary trunk is cut-off just above the commissures. This allows for a tensionless anastomosis and provides enough tissue to cover the holes created by the harvesting of coronary arteries. In addition, deep mobilisation of the pulmonary arteries is necessary for the tensionless anastomosis between the neopulmonary valve and pulmonary trunk<sup>4,5</sup>

#### Data analysis

Presence of pulmonary stenosis was assessed in relation to its potential risk factors:

Quantitative variables:

- age at operation [days]
- weight at the time of operation [g]
- aortic cross clamp time [min] this variable is related to the duration of the main part of operation; it is usually longer when additional defects need to be repaired or unexpected problems need to be solved.
- year of operation [year] this continuous variable was obtained as a measure of centre experience –values between 1 and 30 were respectively assigned to patients operated on between 1991 and 2020.

### Qualitative variables:

• associated CHDs:

*ventricular septal defects* – this group of patients consisted of all cases of ventricular septal defect closed during the arterial

switch operation (small muscular ventricular septal defects that did not require operation were not included).

- *aortic arch anomalies* all cases of arch hypoplasia, coarctation of the aorta and interruption of the aortic arch repaired during the arterial switch operation were included in this group.
- coronary anomalies the presence of coronary anomalies was assessed directly during surgery.
- *Taussig–Bing anomaly* this group consisted of patients with a double-outlet right ventricle (DORV) anatomy associated with subpulmonary ventricular septal defect and, frequently, a smaller aortic valve and ascending aorta.
- nonfacing commissures this variable was assessed during preoperative echocardiography and confirmed by the surgeon. The presence of significant commissural mismatch often requires modification of the landing zone for the transferred coronary arteries.
- arterial valve discrepancy this group includes patients with a difference above 20% in the size of the pulmonary and aortic valves. The size of the arterial valves was checked in a pre-operative echocardiographic study, and the disproportion was always confirmed intraoperatively.
- *pulmonary artery reconstruction with a patch* at our institute, most of the arterial operations are performed with direct pulmonary anastomosis. In selected cases where there was a risk of coronary compression or it was impossible to adequately mobilise the pulmonary branches, fresh autologous pericardium was used for pulmonary reconstruction.
- *pulmonary artery banding* in some rare cases of late-diagnosed transposition of the great arteries, especially in the early era of arterial switch operations or in the presence of multiple/apical ventricular septal defects, pulmonary banding was used as a bridge to the final surgery.

All these factors were checked to see if they impacted pulmonary stenosis as a continuous variable (maximum flow speed in the pulmonary trunk). Because from the clinical point of view, significant stenosis is an important complication, we also created a binary dependent variable separating patients with moderate and severe pulmonary stenosis, and again, we checked its potential relation with all analysed risk factors. The frequency of reoperation and catheter interventions related to pulmonary stenosis in patients with transposition of the great arteries after the arterial switch operation was presented in a time-related analysis. All variables presented above were checked to determine if they were significantly related to these events.

#### Statistical analysis

All quantitative variables are presented as the mean and standard deviation or median and interquartile range depending on the normality of their distribution. All qualitative variables are presented as percentages.

Assessment of the potential risk factors for pulmonary stenosis was performed in two ways: first, the speed flow in the pulmonary trunk was taken as a continuous dependent variable, and the impact of the tested variables was checked using linear regression – univariable as a first step to select significant factors and create an optimal multivariable linear model. The second approach was to test the presence of clinically significant pulmonary stenosis in univariable and multivariable logistic regression.

Time-related analyses of risk factors for interventional treatment and reoperations were performed using a Cox regression model.

To assess the impact of clinically significant pulmonary stenosis on survival, Kaplan–Meier curves and the log-rank test were used.

#### Results

Between 1991 and 2020, 848 arterial switch operations were performed in patients with all simple and complex transpositions of the great arteries. All these procedures were performed by one cardiac surgery team led by JJM.<sup>45</sup> The overall early mortality was 6.96% (59 patients out of 848), and the late mortality was 2.53% (20 patients out of 789 survivors). The majority of late deaths occurred in the first year after the operation (65%, 13/20 patients).

The mean follow-up for all patients was 10.62 years (SD 7.65; range 0–26.22). For the follow-up time, we included only control visits, including echocardiographic studies, both ambulatory and during hospitalisation. Among the study group, 29 patients (3.5%) were lost to follow-up. Because of the pandemic situation, some patients did not show up for the planned ambulatory or clinical check-ups, but we contacted them or their parents to exclude the reoperation or reintervention in other centres and to invite them for a routine check-up.

Among all study groups, 243 (28.66%) patients developed mild pulmonary stenosis with a maximum pressure gradient between 16 and 36 mmHg, 43 patients (5.07%) had moderate stenosis with a pressure gradient over 36 to 64 mmHg, and 45 patients (5.31%) had severe pulmonary stenosis with a flow speed over 4 m/s and a maximum pressure gradient over 64 mmHg. Among the analysed risk factors in multivariable linear regression, aortic arch anomalies associated with transposition of the great arteries, patch reconstruction of the pulmonary artery, and coronary anomalies were significantly associated with a higher pressure gradient through the pulmonary trunk post-operatively. In the multivariable logistic regression for significant pulmonary stenosis, the same predictors were shown to be independent risk factors (Supplementary Table S1).

During the follow-up, 38 patients with transposition of the great arteries after an arterial switch operation required transcatheter interventions, most of whom – 21 – underwent procedures related to pulmonary stenosis. At the end of follow-up, freedom from transcatheter intervention related to pulmonary stenosis was 96.56% (Fig 1A). In the Cox regression model, pulmonary reconstruction with patches, aortic arch anomalies, and ventricular septal defects associated with transposition of the great arteries were significant risk factors for percutaneous interventions related to pulmonary stenosis (Supplementary Table S2).

In our group, we did not perform any early reoperations (<30 days after surgery or before discharge home) because of pulmonary stenosis. For one patient, early reoperation included reanastomosis of the major pulmonary artery with pericardial patch implantation, but this was related to right coronary artery compression after the initial direct anastomosis.

During post-operative follow-up, nine patients required reoperation because of pulmonary artery stenosis, and one patient required more than one reoperation and ultimately required a homograft implantation. At the end of follow-up, freedom from reoperation because of pulmonary stenosis was 98.5% (Fig 1B). Similar to the pulmonary interventions, almost all of the reoperations performed due to pulmonary stenosis were conducted in the first 10 years after the arterial switch operation. Among the analysed risk factors, patch reconstruction of the pulmonary artery, aortic arch anomalies, and aortic cross-clamping time were shown to be significant risk factors for pulmonary reoperation in the multivariable Cox regression model (Supplementary Table S3). Significant pulmonary stenosis did not impact post-operative survival (Fig 2A). When we considered all cases of mortality, the probability of survival was higher in the group of patients with pulmonary stenosis than in the group without it, but the difference was not statistically significant. The early mortality among all patients was related to other reasons, and the majority of patients had no diagnosed pulmonary stenosis. When we included only late mortality in the analysis (Fig 2B), the Kaplan–Meier curves showed a higher probability of survival in patients without stenosis, but the difference was still not significantly different (p = 0.213).

#### Discussion

Pulmonary artery stenosis is the most frequent complication after the arterial switch operation.<sup>1-3</sup> The native aortic valve arising from the right ventricle loses a significant part of its sinuses after the harvesting of coronary arteries, and the pulmonary trunk moves from the posterior to the anterior position during the LeCompte manoeuvre. Both of these factors make the pulmonary trunk more susceptible to stretching and narrowing after arterial switching. Additionally, the transferred coronary arteries are directly behind the posterior wall of the pulmonary trunk, and to achieve a successful operation, it is critical to avoid tension and potential pressure on proximal coronary arteries in this region.<sup>4,5</sup> Patch reconstruction makes it easier to keep the proximal coronaries safe, but in our cohort, it increased the risk of pulmonary stenosis, percutaneous pulmonary interventions, and reoperations. The complex suture line established during pulmonary trunk reconstruction is responsible for the potential development of post-operative stenosis at the lower valvular level - deep in the sinuses, close to the apex of the leaflets - and very high, just before the bifurcation. Implantation of the patch makes the suture line even more complex and may lead to stenosis because of degeneration of the implanted tissue during follow-up. In our centre, direct reconstruction is the method of choice during an arterial switch operation, and patch reconstruction is an option when local adaptation of tissue is insufficient for establishing a tensionless anastomosis. Good results from patch reconstruction have been reported from other cardiac surgery centres, where it is the preferable surgical choice, suggesting that the best method is probably that most familiar to the surgeon.<sup>6–9</sup>

In addition to patch reconstruction, aortic arch anomalies were significantly correlated with pulmonary stenosis and related interventions and reoperations after the arterial switch operation. Coarctation of the aorta and a hypoplastic or interrupted aortic arch are associated with a hypoplastic aortic valve and ascending aorta. In transposition physiology, they create a narrowed RV outflow tract, which may be a reason for the post-operative pulmonary stenosis. A smaller valve and additional suturing of the supravalvular part to the pulmonary trunk may result in worse, inadequate growth potential for proper, unrestricted pulmonary flow.<sup>10</sup>

The presence of coronary anomalies was associated with pulmonary stenosis. The most crucial part of the arterial switch operation is coronary transfer – it is important to keep the proximal pattern of the coronaries as close to the original as possible. The presence of coronary anomalies requires modification of the coronary button shape, size, and destination. This may lead to modification of the pulmonary anastomosis to avoid pressure on the proximal coronaries. Sometimes the coronary pattern determines the need for patch reconstruction.

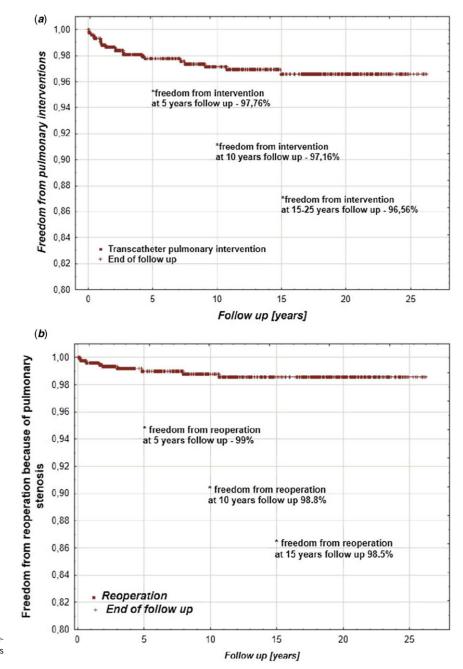

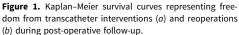

In our group, significant pulmonary stenosis did not significantly impact post-operative survival. The overall, early, and late mortality is comparable to that reported in the literature, including the all-centre experience.<sup>2,11,12</sup> When accounting for all-cause mortality, the probability of survival was even higher in patients with pulmonary stenosis. This is mainly related to the fact that the early mortality was in all cases related to factors other than pulmonary stenosis, mostly to coronary transfer. When we excluded early mortality from the analysis, the probability of survival was higher in patients without pulmonary stenosis, but the difference was not statistically significant. Detailed analysis of all late deaths (20 patients) confirmed that none was related to pulmonary stenosis.

In our study, almost all significant cases of pulmonary stenosis occurred in the first 2 years after surgery. If stenosis occurs, it may

develop and increase over time, but spontaneous improvement is also possible. In patients initially lacking signs of pulmonary stenosis, the later development of significant stenosis is rare; in our group, we only had nine such patients.

Most of the percutaneous interventions and reoperations were performed in the first 5–10 years after surgery; similar data may be found in the literature.<sup>6,11,13–16</sup> In our centre, less invasive transcatheter treatment is always a procedure of choice. Balloon plasty may have a limited durability, and restenosis may occur, but even in such cases, reoperation is delayed, which is especially important in small babies. Stent implantation is also an option for patients with stenosis of the pulmonary branches and ensures a good long-lasting effect, but further redilatation is usually necessary. In patients with severe pulmonary stenosis



and a poor echocardiographic window, we usually perform CT with 3D reconstruction of the pulmonary artery to choose the best method of treatment and plan the reintervention.

## Conclusions

Pulmonary stenosis in patients with transposition of the great arteries after an arterial switch operation is a common complication. If significant, it occurs most frequently in the first 2 years after surgery, and it is the most frequent reason for post-operative interventions and reoperations. Patch reconstruction and aortic arch anomalies increase the risk of significant pulmonary stenosis and related interventions and reoperations.

Supplementary material. To view supplementary material for this article, please visit https://doi.org/10.1017/S1047951122002670

#### Acknowledgements. None.

**Financial support.** This research received no specific grant from any funding agency in commercial or not-for-profit sectors.

Conflict of interest. None.

**Ethical standards.** This study was approved by the local ethics board committee which waived the need of informed consent.

#### References

- 1. Kirzner J, Pirmohamed A, Ginns J et al. Long-term management of the arterial switch patient. Curr Cardiol Rep 2018; 20: 68.
- 2. Morfaw F, Leenus A, Mbuagbaw L et al. Outcome after corrective surgery for congenital dextro-transposition of the arteries using the arterial switch technique: a scoping systemic review. Syst Rev 2020; 9: 231.

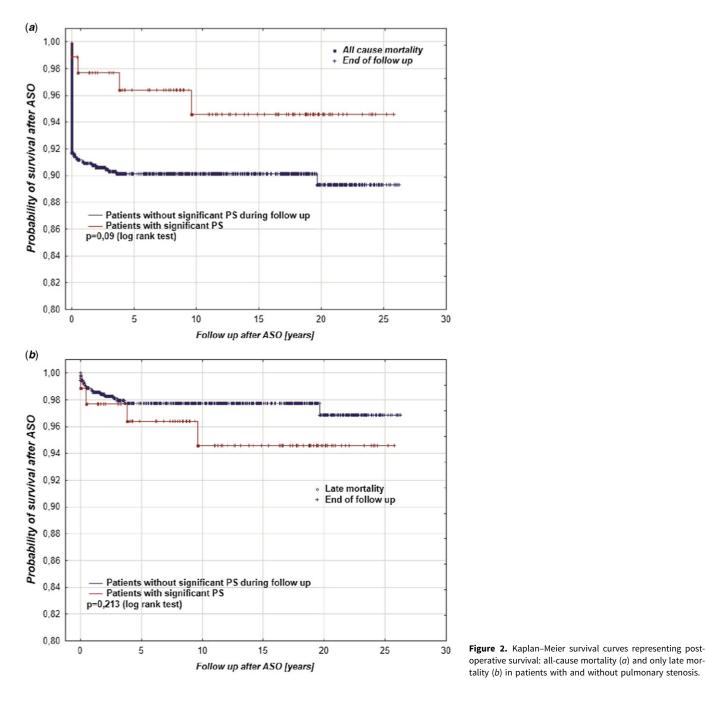

- 3. Oda S, Nakano T, Sugiura J et al. Twenty-eight years' experience of arterial switch operation for transposition of the great arteries in a single institution. Eur J Cardiothorac Surg 2012; 42: 674–679.
- Michalak KW, Sobczak-Budlewska K, Moll JJ et al. Can we predict potentially dangerous coronary patterns in patients with transposition of the great arteries after arterial switch operation? Cardiol Young 2019; 29: 1350–1355.
- Moll M, Michalak KW, Sobczak-Budlewska K et al. Coronary artery anomalies in patients with transposition of the great arteiries and their impact on postoperative outcomes. Ann Thorac Surg 2017; 104: 1620–1628.
- Walter EM, Miera O, Nasseri B et al. Onset of pulmonary stenosis after arterial switch operation for transposition of great arteries with intact ventricular septum. HSR Proc Intensive Care Cardiovasc Anesth 2011; 3: 177–187.
- Prifti E, Crucean A, Bonacchi M et al. Early and long term outcome of the arterial switch operation for transposition of the great arteries: predictors and functional evaluation. Eur J Cardiothorac Surg 2002; 22: 864–873.
- Serraf A, Roux D, Lacour-Gayet F et al. Reoperation after arterial switch operation for transposition of the great arteries. J Thorac Cardiovasc Surg 1995; 110: 892–899.
- Ullmann MV, Gorenflo M, Bolenz C et al. Late results after extended pulmonary artery reconstruction in the arterial switch operation. Ann Thorac Surg 2006; 81: 2259–2266.

- Losay J, Touchot A, Serraf A et al. Late Outcome After Arterial Switch Operation for Transposition of the Great Arteries. Circulation 2001; 104 (suppl): 121–126.
- Van der Palen R, Blom NA, Kuipers IM et al. Long-term outcome after the arterial switch operation: 43 years of experience. Eur J Cardiothorac Surg 2021; 59: 968–977.
- Villafane J, Lantin-Hermoso MR, Bhatt AB et al. D-transposition of the great arteries. The current era of the arterial switch operation. J Am Coll Cardiol 2014; 64: 498–511.
- Shim M, Jun T, Yang J et al. Current expectations of the arterial switch operation in a small volume center: a 20-year, single-center experience. J Cardiovasc Surg 2016; 11: 34.
- Nellis JR, Turek JW, Aldoss OT et al. Intervention for supravalvular pulmonary stenosis after the arterial switch operation. Ann Thorac Surg 2016; 102: 154–162.
- Raju V, Burkhart HM, Durham 3rd LA et al. Reoperation after arterial switch: a 27-year experience. Ann Thorac Surg 2010; 38: 714–720.
- Cleuziou J, Vitanova K, Pabst von Ohain J et al. Incidence and risk factor for right ventricular outflow tract obstruction after the arterial switch operation. Thorac Cardiovasc Surg 2019; 67: 37–43.