# Laryngology & Otology

cambridge.org/jlo

# Middle-ear carcinoid tumour metastasising to the parapharyngeal space and the parotid gland

M P Sato 📵, N Otsuki, S Iwamoto and K Doi

Department of Otorhinolaryngology, Kindai University Faculty of Medicine, Osakasayama, Osaka, Japan

# **Clinical Record**

Dr M Sato takes responsibility for the integrity of the content of the paper

**Cite this article:** Sato MP, Otsuki N, Iwamoto S, Doi K. Middle-ear carcinoid tumour metastasising to the parapharyngeal space and the parotid gland. *J Laryngol Otol* 2023; **137**:112–116. https://doi.org/10.1017/S0022215122000287

Accepted: 24 January 2022 First published online: 31 January 2022

#### Key words:

Carcinoid Tumor; Middle Ear; Neck Dissection; Parapharyngeal Space; Parotid Gland

## **Author for correspondence:**

Dr Mitsuo P Sato, Department of Otorhinolaryngology, Kindai University Faculty of Medicine, Ohno-higashi 377-2, Osakasayama, Osaka 589-8511, Japan E-mail: qqd755pd@spice.ocn.ne.jp Fax: +81 72 366 0206

#### **Abstract**

**Background.** Middle-ear carcinoid tumour is a rare malignant tumour with an indolent course occasionally causing regional or distant metastasis. This paper presents a case of middle-ear carcinoid tumour metastasising to the parapharyngeal space and the parotid gland 20 years after the first surgery.

Case report. A 35-year-old woman who underwent multiple tympanomastoidectomies for middle-ear carcinoid presented with tumours of both the parapharyngeal space and parotid gland, detected by regular imaging. Based on the clinical course, metastatic relapse of middle-ear carcinoid was suspected. This was treated with subtotal parotidectomy with elective neck dissection (levels II and III), leading to the pathological diagnosis of carcinoid tumour. A cervico-parotid approach was selected to avoid complications associated with parapharyngeal space tumour removal. Transient facial palsy (House–Brackmann grade III) occurred, which completely recovered two months after surgery.

**Conclusion.** Awareness of parapharyngeal space tumours possibly caused by metastasis from a middle-ear tumour is necessary.

## Introduction

Carcinoid tumours commonly arise from the digestive tract, bronchi and lungs, but rarely from the middle ear. Middle-ear carcinoid tumours are now considered potentially malignant based on some reports of regional nodal involvement and distant metastasis. In particular, patients with local relapses occurring a long time after the first surgery are likely to experience nodal involvement, suggesting that long-term observation is necessary.

Here, we report a case of middle-ear carcinoid tumour that metastasised to the parapharyngeal space and the parotid gland 20 years after the initial surgery. To the best of our knowledge, this is the first report of metastasis to the parapharyngeal space.

Our report highlights the need for attention to be paid to the parapharyngeal space on computed tomography (CT) scans in patients with middle-ear malignant tumours, associated with the lymphatic drainage of the middle-ear mucosa towards the parapharyngeal space. Because of difficulties in performing fine-needle aspiration to lesions in the parapharyngeal space, detailed medical history-taking and magnetic resonance imaging (MRI) are recommended to distinguish carcinoid tumour metastasis from benign tumours, such as neurinoma and low-grade malignant parotid tumours with metastasis.

# Case report

A 35-year-old woman with a history of multiple surgical procedures for middle-ear tumours was referred to our hospital with tumours in the parapharyngeal space and the parotid gland on the right side.

At the age of 15 years, she underwent the first stage of tympanoplasty because of the suspicion of a benign tumour located in the middle ear. An intra-operative rapid pathological diagnostic examination suggested a benign tumour; however, the pathological examination indicated carcinoid tumour.

After a year, a whitish tumour recurred and extended from the facial recess to the antrum, as observed in the second stage of tympanoplasty. The intra-operative rapid pathological diagnosis was carcinoid tumour; therefore, mastoidectomy with canal wall down was performed following complete removal of the tumour, and the ossicular chain was finally reconstructed. Subsequently, regular follow-up CT was undertaken twice a year.

Local relapse was suspected on CT four years after the second surgery. During surgery, it was observed that the middle ear was filled with the tumour, extending anteriorly to the Eustachian tube and posteroinferiorly to the tympanic sinus. Removal of the posterior, inferior and anterior walls of the external ear canal exposed the whole tumour, which was completely resected with a stapes superstructure. However, early local relapse around the cochlea was detected during the planned tympanoplasty within six months. The

© The Author(s), 2022. Published by Cambridge University Press on behalf of J.L.O. (1984) LIMITED

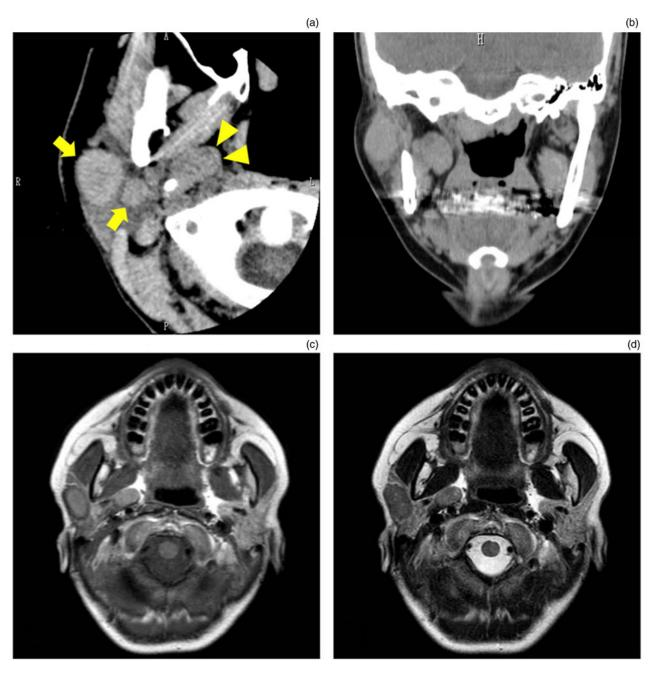

Fig. 1. Plain axial computed tomography (CT) image (a) showing a single tumour in the parapharyngeal space (arrowheads) and multiple tumours in the parotid gland (arrows). In the coronal CT image (b), an oval-shaped tumour adjacent to the medial pterygoid muscle is observed in the parapharyngeal space. On T1-weighted and T2-weighted magnetic resonance imaging scans (c & d), these tumours show isointense and heterogeneous hypointense signals, respectively. A = anterior; R = right; L = left; H = head

tumour, which extended close to the jugular bulb and carotid canal, was resected by carefully drilling the temporal bone extensively. As a result of early planned surgery, no local recurrence has occurred since then.

After 15 years, unexpectedly, a regular CT scan revealed a well-circumscribed tumour with a diameter of 17 mm in the parapharyngeal space and multiple smooth-marginated tumours in the parotid gland (Figure 1). T1-weighted and T2-weighted MRI scans showed isointense and heterogeneous hypointense signals in these tumours. These elastic, hard tumours, with good mobility, did not cause pain or facial palsy. The fine-needle aspiration specimen of the parotid tumour was insufficient for a definitive diagnosis, necessitating an open biopsy. Based on the above findings, metastatic recurrence of carcinoid tumour or low-malignant parotid tumour with metastasis to the parapharyngeal space was suspected.

After obtaining informed consent, we planned a subtotal parotidectomy to preserve the facial nerve, and elective neck dissection (levels II and III). The intra-operative rapid pathological diagnosis of a level III lymph node showed no malignancy. The tumour in the superficial parotid was revealed as carcinoid tumour; thus, a planned range of neck dissections were performed prophylactically. Subtotal parotidectomy with preservation of all facial nerve branches using a nerve integrity monitoring system (Medtronic Xomed, Jacksonville, Florida, USA) was also performed as planned.

Overall, there were four tumours within the parotid gland. A cervico-parotid approach was used to reach the parapharyngeal space. After the stylomandibular ligament was cut and the mandibular angle was raised, a yellowish tumour was exposed and removed, to avoid damaging the glossopharyngeal nerve, the pharyngeal branch of the vagus nerve, and facial nerve

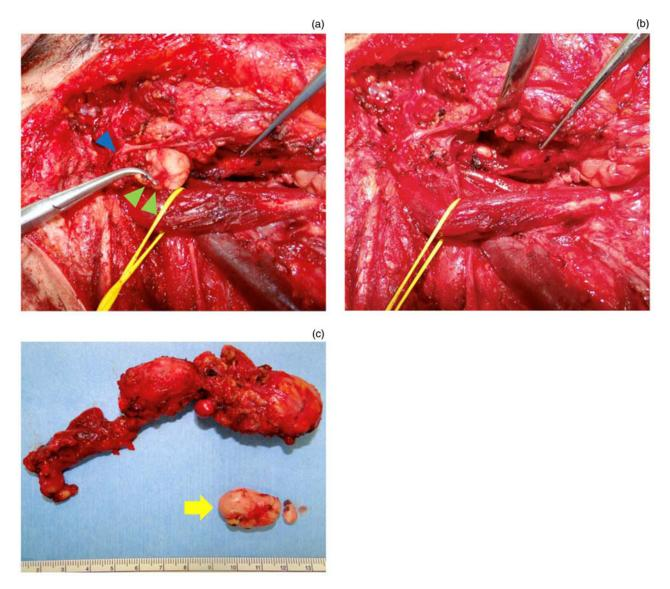

Fig. 2. Tumour extracted from the parapharyngeal space (a). The digastric muscle was pulled out (yellow string). The blue arrowhead indicates the facial nerve, and the green arrowheads indicate the tumour. (b) Image after removal of the tumour. The specimens are shown in (c). The yellow arrow indicates the tumour excised from the parapharyngeal space.

(Figure 2). As there were no complications except temporary facial palsy of House–Brackmann grade III, the patient was discharged 5 days post-surgery. The facial palsy completely recovered within two months.

Histopathological examination of the parapharyngeal space and parotid gland tumours showed proliferation of mildly atypical cells arranged in trabecular and ribbon patterns on haematoxylin and eosin staining. Immunohistochemical analysis showed that these cells were positive for cytokeratin AE1/AE3 and synaptophysin, but negative for chromogranin A, indicating carcinoid tumour (Figure 3). The Ki-67 index was 0.6 per cent, and no invasion into the surrounding structures was found. A total of 22 cervical lymph nodes excised by neck dissection showed no malignancy. No adjuvant therapy was administered, and no relapse occurred during the nine months after surgery.

# **Discussion**

We report a case of middle-ear carcinoid tumour metastasising to the parapharyngeal space and parotid gland. Approximately 55 cases of middle-ear carcinoid tumour have been reported.<sup>4</sup> Based on both clinical aspects of an indolent course and historical aspects of the lack of necrosis and significant mitotic

activity, middle-ear carcinoid was previously considered to be benign; however, regional and distant metastases have been reported in eight cases, suggesting that the carcinoids should be classified as having a low-grade malignancy.<sup>2</sup> The mean duration between initial diagnosis and metastasis was 14.1 years.<sup>4</sup>

To the best of our knowledge, this is the first report of metastasis to the parapharyngeal space, based on the search results for the key words 'carcinoid tumour' and 'metastasis' in the PubMed database. According to a systematic review by Riffat *et al.*,<sup>5</sup> approximately 80 per cent of tumours in the parapharyngeal space are benign and 20 per cent are malignant. These lesions commonly originate from the parotid gland and neurons.<sup>6</sup> Although metastasis to the parapharyngeal space is rare, the spread of cancer of the pharynx and the thyroid has occasionally been reported.<sup>7,8</sup> As the parapharyngeal space contains numerous lymphatics, including drainage of the middle-ear mucosa, this can be a site of metastasis from a middle-ear tumour.<sup>9</sup> Physicians should be aware that solitary lesions emerging in the parapharyngeal space could be mistaken for benign tumours such as neurinoma.

During surgery, the approach to the parapharyngeal space is also important, and should be determined depending on the age and condition of the patient, and on the size and location of the

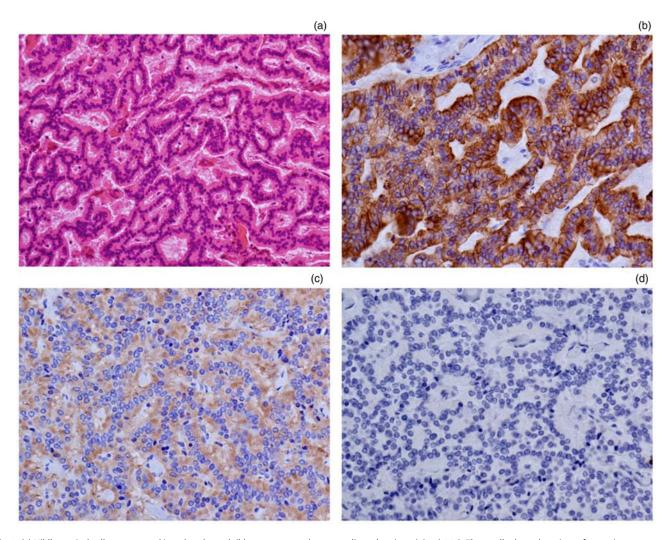

Fig. 3. (a) Mildly atypical cells are arranged in trabecular and ribbon patterns on haematoxylin and eosin staining (×200). These cells showed no signs of necrosis or mitotic activity. Cells are strongly positive for AE1/AE3 (×400) (b) and positive for synaptophysin (×400) (c), but negative for chromogranin A (×400) (d).

tumour.<sup>10</sup> In this case, the cervico-parotid approach was selected because the patient was a younger woman with a 17 mm tumour in the pre-styloid compartment of the parapharyngeal space, and subtotal parotidectomy was necessary.

Surgical management of parapharyngeal space tumours is subject to residual or metastatic relapse. In our case, at first, residual recurrence could be suspected in terms of carcinoid tumour extending close to the carotid canal at the last local relapse; however, the likelihood appeared to be low based on the imaging findings of a well-circumscribed tumour apart from the carotid canal, and with no previous bone invasion. Therefore, the parapharyngeal space tumour was considered metastatic and was removed to reduce complications. Neck dissection was planned for levels II–V of the malignant parotid tumour if the intra-operative rapid pathological diagnosis of level III lymph nodes had revealed malignancy. The examination showed no malignancy, leading to the decision to perform neck dissection only for levels II and III.

According to a previous report, regional metastasis of a middle-ear carcinoid tumour is likely to occur in patients with local recurrence after a long period following tumour resection.<sup>3</sup> Thus, careful, complete tumour removal is important to prevent metastasis. Nevertheless, the middle ear has a complicated small space containing blind spots (such as the facial recess and tympanic sinus) and has important organs (such as the inner ear and facial nerve), suggesting that tumour resection with adequate surgical margins is difficult.<sup>11</sup> Indeed,

the surgical recurrence rate is 18–22 per cent. <sup>12,13</sup> If the ossicular chain is involved and not removed, recurrence is much more likely. <sup>14</sup> Therefore, radical mastoidectomy should have been selected during the second surgery. Conversely, recurrence has been reported even after radical tympanomastoidectomy, and a patient in one case finally underwent extended subtotal petrosectomy for complete removal of the lesions. <sup>14</sup> A better way to prevent recurrence may be radical mastoidectomy with endoscopy, securing adequate vision. The resulting hearing loss can be improved using bone-anchored hearing aids or middle-ear implants.

- Middle-ear carcinoids may metastasise to the parapharyngeal space
- Solitary lesions in the parapharyngeal space may be carcinoid metastasis
- Metastatic carcinoid lesions in the parapharyngeal space should be removed to avoid complications
- Radical mastoidectomy should be the planned initial surgery for middle-ear carcinoid tumours to prevent relapse and metastases
- A planned second surgery within a year may be useful

Although the period between primary surgery and local recurrence is reported to range from 15 to 33 years, some cases recur within a year, 4,15 as in our case. A planned second-stage tympanoplasty that narrows the interval may be required to lower the possibility of residual recurrence. Staged surgery after six months was effective for local control of the carcinoid in our case, whereas long-term observation was required in

preparation for metastasis. Staged surgery performed within at least a year may be recommended to properly manage a middle-ear carcinoid tumour.

An indicator of metastasis has not been reported to date. In the pathological examination of Ki-67 immunoreactivity, an indicator of the ability of tumour proliferation, the majority of small-cell carcinomas show higher than 25 per cent immunoreactivity; <sup>16</sup> however, Ki-67 immunoreactivity of middle-ear carcinoid tumours is generally very low, as in the case of our patient (0.6 per cent). <sup>17</sup> Further studies on the genetic analysis of metastatic factors should be conducted in the future. <sup>18,19</sup>

Competing interests. None declared

# References

- 1 Sahan M, Yildirim N, Arslanoğlu A, Karslioğlu Y, Kazikdasş KC. Carcinoid tumor of the middle ear: report of a case. Am J Otolaryngol 2008;29:352–6
- 2 Fundakowski CE, Chapman JR, Thomas G. Middle ear carcinoid with distant osseous metastasis. *Laryngoscope* 2013;123:779–82
- 3 Salzman R, Stárek I, Tichá V, Skálová A, Kučera J. Metastasizing middle ear carcinoid: an unusual case report, with focus on ultrastructural and immunohistochemical findings. Otol Neurotol 2012;33:1418–21
- 4 Liu G, Chen F, Li JN, Liu SX. Carcinoid tumor of the middle ear: a case report and review of literature. Int J Clin Exp Pathol 2014;7:7105–9
- 5 Riffat F, Dwivedi RC, Palme C, Fish B, Jani P. A systematic review of 1143 parapharyngeal space tumors reported over 20 years. Oral Oncol 2014;50:421–30
- 6 López F, Suárez C, Vander Poorten V, Mäkitie A, Nixon IJ, Strojan P et al. Contemporary management of primary parapharyngeal space tumors. Head Neck 2019;41:522–35
- 7 Teshima M, Otsuki N, Shinomiya H, Morita N, Furukawa T, Morimoto K et al. Impact of retropharyngeal lymph node dissection in the surgical treatment of hypopharyngeal cancer. Head Neck 2019;41:1738–44

- 8 Otsuki N, Nishikawa T, Iwae S, Saito M, Mohri M, Nibu K. Retropharyngeal node metastasis from papillary thyroid carcinoma. *Head Neck* 2007;**29**:508–11
- 9 Batsakis JG, Sneige N. Parapharyngeal and retropharyngeal space diseases. Ann Otol Rhinol Laryngol 1989;98:320-1
- 10 Prasad SC, Piccirillo E, Chovanec M, La Melia C, De Donato G, Sanna M. Lateral skull base approaches in the management of benign parapharyngeal space tumors. Auris Nasus Larynx 2015;42:189–98
- 11 Sato MP, Saito K, Fujita T, Seo T, Doi K. Primary liposarcoma with cholesteatoma in mastoid. *J Int Adv Otol* 2020;**16**:134–7
- 12 Torske KR, Thompson LD. Adenoma versus carcinoid tumor of the middle ear: a study of 48 cases and review of the literature. Mod Pathol 2002;15:543–55
- 13 Pellini R, Ruggieri M, Pichi B, Covello R, Danesi G, Spriano G. A case of cervical metastases from temporal bone carcinoid. Head Neck 2005;27:644–7
- 14 Knerer B, Matula C, Youssefzadeh S, Ulrich W, Swoboda H. Treatment of a local recurrence of a carcinoid tumor of the middle ear by extended subtotal petrosectomy. Eur Arch Otorhinolaryngol 1998;255:57–61
- 15 Ramsey MJ, Nadol JB Jr, Pilch BZ, McKenna MJ. Carcinoid tumor of the middle ear: clinical features, recurrences, and metastases. *Laryngoscope* 2005;115:1660-6
- 16 Aslan DL, Gulbahce HE, Pambuccian SE, Manivel JC, Jessurun J. Ki-67 immunoreactivity in the differential diagnosis of pulmonary neuroendocrine neoplasms in specimens with extensive crush artifact. Am J Clin Pathol 2005;123:874–8
- 17 Aoki M, Mizuta K, Ueda N, Yamada N, Ito Y, Kato H et al. Surgical treatment by partial petrosectomy for a middle-ear carcinoid with progressive extension: a case report and review of the literature. Int J Otolaryngol 2010;2010;818673
- 18 Warth A, Herpel E, Krysa S, Hoffmann H, Schnabel PA, Schirmacher P et al. Chromosomal instability is more frequent in metastasized than in non-metastasized pulmonary carcinoids but is not a reliable predictor of metastatic potential. Exp Mol Med 2009;41:349-53
- 19 Kim HS, Yi SY, Jun HJ, Ahn JS, Ahn MJ, Lee J et al. L1 cell adhesion molecule as a predictor for recurrence in pulmonary carcinoids and large-cell neuroendocrine tumors. APMIS 2009;117:140-6