Journal of Radiotherapy in Practice

cambridge.org/jrp

Case Study

Cite this article: Mousli A, Ayadi H, Yousfi A, Abidi R, and Nasr C. (2023) Management of a facial nerve schwannoma with fractionated stereotactic radiotherapy: a case report. *Journal of Radiotherapy in Practice*. **22**(e101), 1–5. doi: 10.1017/S1460396923000110

Received: 14 November 2022 Revised: 8 February 2023 Accepted: 17 February 2023

Keywords:

facial nerve neuroma; fractionated stereotactic radiotherapy; tumour control; benign tumour; facial nerve; neuroma

Corresponding author: Alia Mousli, Department of Oncology, Radiotherapy, Institute of Salah Azaiez,Tunis, Tunisia; Email: alia_1709@LIVE.fr

© The Author(s), 2023. Published by Cambridge University Press.



Management of a facial nerve schwannoma with fractionated stereotactic radiotherapy: a case report

Alia Mousli^{1,2}¹⁰, Hadhemi Ayadi¹, Amani Yousfi^{1,2}, Rim Abidi^{1,2} and Chiraz Nasr^{1,2}

¹Department of Oncology Radiotherapy, Institute of Salah Azaiez, Tunis, Tunisia and ²University Tunis El Manar, Tunis, Tunisia

Abstract

Introduction: Neuroma of the facial nerve (NFN) is an extremely rare benign tumour that can involve any segment of the facial nerve. It is revealed by facial weakness with or without hearing loss and has commonly been managed by microsurgery. Our purpose is to systematically review the literature about the role of fractionated stereotactic radiotherapy (FSRT) on the treatment of NFN.

Clinical case: We report the case of a 70-year-old-woman who presented progressively worsening facial paralysis associated with mild conductive hearing loss and dizziness. The multimodal magnetic resonance imaging (MRI) was very suggestive of an intrapetrous neuroma, centred on the tract of the VII nerve and the left geniculate ganglion. She was treated by FSRT at the dose of 18 Gy in three fractions on the isodose line 80 %. After 18-month follow-up, she reported a facial weakness improvement. The MRI revealed a stable disease.

Conclusion: The clinical presentation of the schwannoma of the facial nerve depends essentially on its location. It is therefore very variable, ranging from an isolated mild hearing loss to a vestibular syndrome with facial paralysis. Through this observation with literature review, we reported a long-term tumour control with improvement of pre-treatment symptomatology with FSRT.

Introduction

Neuroma of the facial nerve (NFN) is a rare benign tumour involving the cell sheath of Schwann. It accounts for less than 1% of all intrapetrous tumours.¹ It can affect any portion of the nerve from the cerebellopontine angle to the parotid ending with a predilection for labyrinthine (geniculate ganglion) and tympanic portion.² Although NFN were mostly managed by surgical resection, the timing of surgery is controversial due to the inevitability of post-operative House–Brackman grade III facial palsy.^{3–5} It has been demonstrated that fractionated stereotactic radiotherapy (FSRT) has been effective for acoustic neuromas of the cerebellopontine angle or internal auditory canal with minimal morbidity.⁶ Our purpose is to systematically review the literature about FSRT on the treatment of NFN.

Clinical case

Our patient was a 70-year-old-woman who progressively presented for 1 year with an asymmetry of the smile, left palpebral closure defect and hearing loss. The clinical examination revealed left peripheral facial paralysis grade V of House–Brackmann. Otoscopy found a normal-looking eardrum without retrotympanic mass, and vestibular examination was normal. The neurological examination did not show any dysfunction of others cranial pairs. The general examination does not reveal any signs of neurofibromatosis. Tonal audiometry found a slight conductive hearing loss of 25 db with a Rinne of 15 db. Schirmer's test showed preservation of lacrimal secretion on the side of the tumour.

The magnetic resonance imaging (MRI) scan revealed an intrapetrous mass, measuring 10 x 17 mm, centred on the tract of VII nerve and the left geniculate ganglion. There was a homogenous well-circumscribed enhancement after gadolinium injection. It was hypointense on T1-weighted image (WI), hyperintense on T2WI with a high signal on diffusion-weighted image (DWI) and high apparent coefficient diffusion (ADC) values (Figure 1).

The surgery was not indicated in team board due to the high risk of a permanent facial paralysis. We opted for FSRT. We used stereotactic BrainLab mask with an endo-buccal wedge for positioning (Figure 2). An axial acquisition was acquired with a slice thickness of 1mm.

A neuronavigation MRI, for delineation, was performed 10 days prior the computed tomography (CT) simulation. An MRI image fusion between CT was well conducted. Gross tumour volume corresponded to the visible lesion on T1WI, taking into account the 3D heavily

Figure 1. (a) Axial FLAIR images demonstrating an oval-shaped lesion centred on the tract of VII nerve and the left geniculate ganglion. (b) Axial T1-weighted images showing the lesion with low signal intensity. (c) Axial post-contrast showing the well-defined lesion with intense and homogenous enhancement. (d) Axial, (e) sagittal and (f) coronal FLAIR images showing the tract of the left facial nerve and the geniculate ganglion in close contact with the ipsilateral oval-shaped hyperintense lesion.

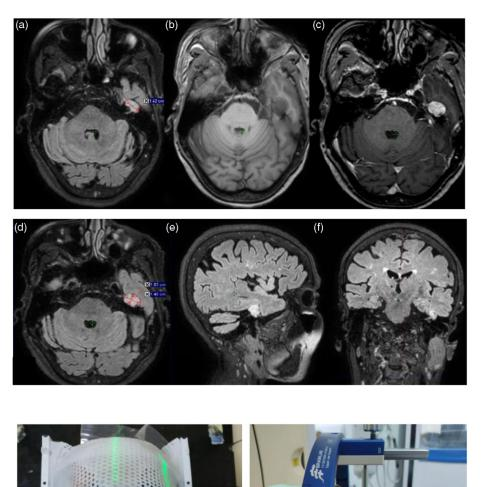

Figure 2. CT simulation: stereotactic BrainLab mask with an endobuccal wedge.

T2-weighted sequence (FIESTA) for a better assessment of the remaining cranial nerves. The planning was performed using the TPS Eclipse (TPS, V13) with an additional jaw (X,Y) maximum field size 4 cm x3 cm. The patient received a total dose of 18 Gy every other day with 6 Gy per fraction on the 80% isodose line. Five non-coplanar arcs were performed in the dynamic conformal arc (DCA) technic selected in our procedure (Figure 3). The plan was calculated using the AAA v13.7 algorithm. The treatment was delivered by an accelerator (Clinac iX, Varian Medical Systems, Palo Alto, CA, USA). FSRT was well tolerated, with neither immediate nor delayed toxicities. Six-month MRI follow-up revealed a slight decrease in tumour size. At 1-year follow-up, the patient began noticing an improvement in her left-sided facial palsy and in her left eyelid. There was no change in the tumour size on MRI. At 18 months, we noticed an improvement of her facial weakness (House-Brackmann grade V to IV) (Figure 4) with stable tumour size.

Discussion

The NFN is extremely rare and accounts for 0.15% to 0.8% of all intracranial tumours.³ Multisegment involvement is also common.⁴ The extension into the cerebellopontine angle constitutes a diagnostic challenge due to the difficulty to distinguish the lesion from vestibular schwannoma.⁵ The bilateral form was never reported, and an association with a neurofibromatosis is rare.^{6,7} It can occur at any age with an average age in the fourth decade with a sex ratio of 1.⁸ The symptoms are usually progressive with an average delay of a 3-year diagnosis and depend essentially on the site of the tumour. It can clinically mimic acoustic neuromas when arising from cerebellopontine angle or internal auditory canal and are often not distinguished until operative intervention.⁹

The CT is the modality of choice for assessing bony changes in the tympanic and mastoid segments, typically showing an enlarged fallopian canal compared with the contralateral side.¹⁰ MRI is the

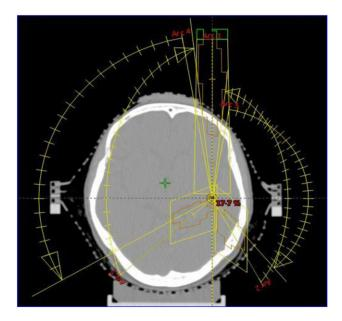

Figure 3. Five non-coplanar arcs (130°, 110°) in the DCA technic.

investigation of choice for the diagnosis and characterisation of facial schwannomas.⁸ It has a high sensitivity for detecting small lesions and high specificity for differentiating a facial and vestibular schwannoma.³

The management of non-vestibular schwannomas is relatively limited. Management strategies include radiological monitoring, microsurgical resection, microsurgery combined with radiosurgery or upfront radiosurgery. The lack of large series and heterogeneous data makes it difficult to suggest a definitive treatment strategy. Although treatment is mostly surgical, the timing of intervention is still controversial. Some authors claimed that it is beneficial to operate as early as possible except in cases of poor general status or advanced age.⁹⁻¹¹ However, others use electromyography to decide on the optimal timing for intervention when the denervation is up than 50%.¹² Wilkinson et al. indicate resection and grafting in case of an enlarging tumour with facial function House-Brackmann (H-B) IV, compressive symptoms or in the case of stereotactic radiation failure.¹³ Abstention with close supervision is only recommended in case of neuromas with normal facial function or minimal paresis H-B less than III.¹⁴

Radiation is an emerging treatment modality for facial schwannomas. Its aim is to avoid further tumour growth and to preserve residual facial function.⁸ Understanding of the mechanisms of radiation on facial nerve schwannomas is limited by the low incidence of these tumours. Thus, given the similarity in location between small acoustic neuromas and cerebellopontine

angle facial nerve neuromas of similar size, and in second part, because of the accumulation of longitudinal data for radiation of vestibular schwannomas in which the facial nerve is in the radiation field, FSRT has been established to be a treatment option.⁸

The risks of FSRT include tumour regrowth, deterioration of facial function, hearing loss and possible malignant degeneration.^{5,13} There have been a few case studies reporting the outcomes of FSRT for FNS, and there was no comparing study between radiosurgery and FSRT.¹⁵ The comparison between both modalities was derived primarily from the existing literature with regard to the treatment of acoustic neuromas, which demonstrated FSRT to have less permanent trigeminal nerve morbidity than stereotactic radiosurgery with comparable efficacy.¹⁶ Hillman et al. studied two patients with facial nerve tumours receiving FSRT of 25 Gy in five fractions, and the facial nerve function was significantly improved for both of them without any tumour growth.¹⁷ In a study of patients with nonacoustic intracranial schwannomas undergoing FSRT, 4 patients having NFN were treated with a dose of 50 Gy delivered in 25 fractions. We found that 50% of patients had subjective improvement in facial symptoms, and 50% noted a regression in tumour size.¹⁸ Showalter et al. studied five patients with FNS treated with 50.4 Gy in 1.8- to 2-Gy fractions and reported 100% tumour control rates.¹⁹ Shi et al. followed eight patients treated for FNS with FSRT to a median dose of 50.4 Gy in 1.8 or 2.0 Gy fractions.¹⁵ Six patients had improvement in clinical symptoms, one patient had stable clinical findings and one patient had worsened House-Brackman grade due to cystic degeneration. In Choi et al. study, six patients were treated with FSRT at a median marginal dose of 18 Gy (range, 15-33 Gy) in one to three sessions. After a median follow-up of 29 months, tumour control was achieved in 41 of the 42 lesions. Eighteen of 42 lesions (43%) decreased in size; 23 tumours (55%) remained stable.²⁰ In the same way, Hong et al. reported an excellent tumour control of 100% for three patients treated with FSRT at 21 to 25 Gy in three to five fractions with good tolerance. The progression-free survival was 71 months clinically and 41 months radiologically.²¹ Many studies have also noted stabilisation or improvement in facial function after SRS (Table 1).

A recent meta-analysis aimed to compare the results of SRS with surgical treatment.²¹ However, most series included heterogeneous groups consisting of patients who had a primary surgical decompression and those who received SRS as the initial treatment. Therefore, it is difficult to make a direct comparison. FSRT seems to be efficient in the treatment of FNS with good tolerance. The choice of FSRT over SRS was derived from a radiobiological standpoint in which there appears to be an intuitive value to fractionation by limiting damage to normal structures while potentially allowing for repair between fractions.

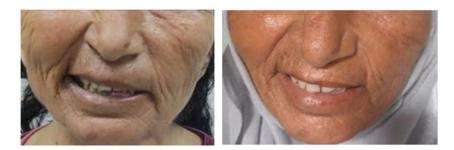

Figure 4. Left peripheral facial palsy grade V versus IV of House–Brackmann, respectively, before and after treatment.

 Table 1. Review of literature for radiosurgery of facial nerve schwannomas

Study	п	Dose (Gy)	Response Tumour size	Facial function	Mean follow-up (months
Mabanta et al. 1999	2	10–15	2 stable	2 stable	32
Hasegawa et al. 1999	2	12.6	1 decrease 1 stable	1 improved 1 stable	42
Isono et al. 2002	1	12	decreased	stable	14
Kida et al. 2007	14	11-16	8 decreased 6 stable	5 improved 8 unchanged 1 worse	31.4
Madhok et al. 2009	6	12-12-5	3 decreased 3 stable	1 improved 5 unchanged	46.6
Litre et al. 2007	11	10-16	4 decreased 6 stable	3 improved 7 unchanged	39
Jacob et al. 2012	6	12-14	5 decreased or stable 1 increased	0 improved 4 unchanged 2 worse	48
Wilkinson et al. 2011	6	12.5-13	3 decrease 1 stable 2 increased	1 improved 5 unchanged	45
Moon et al. 2014	14	12–15	4 decreased 3 stable 6 increased	5 improved 8 stable 1 worsened	31.4
Sheehan et al. 2015	42	11-15	15 decreased 21 stable 4 increased	38 stable, 4 worsened	42
Hasegawa et al. 2016	42	10–16	23 partial remission 19 stable	8 improved 29 stable, 5 worsened	48
J-Nicolas et al. 2018	4	12	4 decreased 1 stable	2 improved 2 stable	31.8
Akyoldaş et al. 2020	11	11-13	4 decreased 7 stable	9 stable 2 worsened	84-3
Shinya et al. 2021	7	12.9	1 increased 6 stable	7 stable	85.5

Conclusion

This article reports the first experience in our institute in the treatment of FNS with FSRT. Tumour control at 18 months was efficient with improvement in pre-treatment symptoms without morbidity. More data and longer follow-up are needed to better evaluate the tumour control and the quality of life.

Acknowledgements.

Competing interests. None.

References

- 1. Cornelius J F, Sauvaget E, Tran Ba Huy P, George B. Surgical treatment of facial nerve schwannomas. Prog Neurol Surg 2008; 21: 119–130.
- 2. Pulec J L. Facial nerve neuroma. Ear Nose Throat J 1994; 73: 721–722; 725–739; 743–752.
- Pathapati D, Barla K, Dayal M, Gati R, Lakota P K. Facial nerve schwannoma: the rare/great mimicker of vestibular schwannoma/ neuroma. Indian J Radiol Imaging 2021; 31: 510–513.
- 4. Chen M-C, Tseng T-M, Hung S-H, Chen P-Y. Facial nerve schwannoma: a case report and review of the literature. Oncol Lett 2014; 8: 2787–2789.

- Lee J D, Lee W-S. Surgical findings to differentiate between facial nerve schwannoma and vestibular schwannoma. Clin Exp Otorhinolaryngol 2014; 7: 157–159.
- Xu F, Pan S, Alonso F, Dekker S E, Bambakidis N C. Intracranial facial nerve schwannomas: current management and review of literature. World Neurosurg 2017; 100: 444–449.
- McRackan T R, Wilkinson E P, Brackmann D E, Slattery W H. Stereotactic radiosurgery for facial nerve schwannomas: meta-analysis and clinical review. Otol Neurotol 2015; 36: 393–398.
- Quesnel A M, Santos F. Evaluation and management of facial nerve schwannoma. Otolaryngologic Clinics of North America 2018; 51: 1179–1192.
- 9. McClelland S, Dusenbery K E, Higgins P D, Hall W A. Treatment of a facial nerve neuroma with fractionated stereotactic radiotherapy. Stereotact Funct Neurosurg 2007; 85: 299–302.
- McRackan T R, Wilkinson E P, Rivas A. Primary tumors of the facial nerve. Otolaryngol Clin N Am 2015; 48: 491–500.
- Chung J W, Ahn J H, Kim J H, Nam S Y, Kim C-J, Lee K-S. Facial nerve schwannomas: different manifestations and outcomes. Surg Neurol 2004; 62: 245–252.
- Abada R, Belamkaddem A, Moujahid S et al. Neurinome du nerf facial a propos d'un cas et revue de la littérature. Journal Tunisien d'ORL et de Chirurgie Cervico-Faciale 2011; 26: 45–48.
- Wilkinson E P, Hoa M, Slattery W H et al. Evolution in the management of facial nerve schwannoma. Laryngoscope 2011; 121: 2065–2074.

- Cho Y S, Choi J E, Lim J H, Cho Y-S. Management of facial nerve schwannoma: when is the timing for surgery. Eur Arch Otorhinolaryngol 2022; 279: 1243–1249.
- Shi W, Jain V, Kim H et al. Fractionated stereotactic radiotherapy for facial nerve schwannomas. J Neurol Surg B Skull Base. Georg Thieme Verlag KG 2016; 77: 75–80.
- Söderlund Diaz L, Hallqvist A. LINAC-based stereotactic radiosurgery versus hypofractionated stereotactic radiotherapy delivered in 3 or 5 fractions for vestibular schwannomas: comparative assessment from a single institution. J Neurooncol 2020; 147: 351–359.
- Hillman T A, Chen D A, Fuhrer R. An alternative treatment for facial nerve tumors: short-term results of radiotherapy. Ear Nose Throat J 2008; 87: 574–577.
- Nishioka K, Abo D, Aoyama H et al. Stereotactic radiotherapy for intracranial nonacoustic schwannomas including facial nerve schwannoma. Int J Radiat Oncol Biol Phys 2009; 75: 1415–1419.

- Showalter T N, Werner-Wasik M, Curran W J, Friedman D P, Xu X, Andrews D W. Stereotactic radiosurgery and fractionated stereotactic radiotherapy for the treatment of nonacoustic cranial nerve schwannomas. Neurosurgery 2008; 63: 734–740; discussion 740.
- Choi C Y H, Soltys S G, Gibbs I C et al. Stereotactic radiosurgery of cranial nonvestibular schwannomas: results of single- and multisession radiosurgery. Neurosurgery 2011; 68: 1200–1208; discussion 1208.
- Hong S, Kagawa K, Sato K, Nomura, Ichi S.. The long-term outcome of cyberknife-based stereotactic radiotherapy for intra/ extracranial nonvestibular schwannomas: a single-center experience. 2021; 21: e21–e21. doi: 10.1016/j.wneu.2022.05.132.
- McRackan T, Wilkinson E, Brackmann D, Slattery W. Stereotactic radiosurgery for facial nerve schwannomas: metaanalysis and clinical review. Otol Neurotol 2015; 36: 393–398.