cambridge.org/cty

Original Article

Cite this article: Gerber N, Lutrario C, Rosenthal M, Platt S, Holzer R, and Flynn P (2024) Coronary artery dilation in nonhospitalised children with asymptomatic or mild COVID-19. Cardiology in the Young 34: 854-858. doi: 10.1017/S1047951123003694

Received: 1 September 2022 Revised: 26 September 2023 Accepted: 2 October 2023 First published online: 31 October 2023

Keywords:

COVID-19; coronary artery dilation; echocardiography

Corresponding author: N. Gerber; Email: nlg9003@med.cornell.edu

Coronary artery dilation in non-hospitalised children with asymptomatic or mild COVID-19

Nicole Gerber¹, Christopher Lutrario³, Michelle Rosenthal¹, Shari Platt¹, Ralf Holzer^{2,3} and Patrick Flynn^{2,3}

¹Division of Pediatric Emergency Medicine, Department of Emergency Medicine, New York-Presbyterian Hospital / Weill Cornell Medicine, New York, NY, USA; ²Division of Pediatric Cardiology, New York-Presbyterian Hospital / Weill Cornell Medicine, New York, NY, USA and ³Department of Pediatrics, New York-Presbyterian Hospital / Weill Cornell Medicine, New York, NY, USA

Abstract

Introduction: Infection with Sars-CoV-2 is known to cause cardiac injury and coronary artery changes in moderate to severe acute COVID-19 and post-acute multisystem inflammatory syndrome in children (MIS-C). However, little is known about the potential for cardiac involvement, in particular coronary artery dilation, in asymptomatic or mild cases of COVID-19. *Methods:* A retrospective review of children \leq 18 years of age with a history of asymptomatic or mild COVID-19 disease who underwent echocardiography after Sars-CoV-2 infection is conducted. Patients were excluded if they had been hospitalised for COVID-19/MIS-C or had a history of cardiac disease that could affect coronary artery dimension. Coronary artery dilation was defined as the Boston Z-score greater than 2.0. Results: One hundred and fifty-seven patients met inclusion criteria with a mean age of 9.4 years (+/- 5.4 years). Eighty-four (54%) patients were identified as having COVID-19 through positive antibody testing. All patients underwent electrocardiogram and echocardiogram as part of their cardiology evaluation. One hundred and thirty-five (86%) patients had a normal evaluation or only a minor variant on electrocardiogram, while 22 patients had abnormalities on echocardiogram, 4 of which demonstrated coronary artery dilation based on the Boston Z-score. Conclusions: Much of the literature for post-infectious screening and follow-up focuses on patients with a history of moderate to severe COVID-19 disease, emphasising the need for surveillance for the potential development of myocarditis. In this study, 4 out of 157 (2.5%) children with a history of asymptomatic or mild COVID-19 disease without MIS-C were found to have some degree of coronary artery dilation. The significance of this finding currently remains unknown.

First identified in December 2019, the SARS-CoV-2 virus rapidly spread across the globe leading to a worldwide pandemic. Early on, New York City saw one of the highest rates of infection.¹ In severe cases of acute COVID-19, the disease is associated with myocardial injury and arrhythmias not directly due to the acute respiratory distress seen in a majority of hospitalised patients.² In comparison to adults, children tend to have a milder disease course. In a large case series of 2,143 children diagnosed with laboratory-verified or clinically diagnosed COVID-19, over 90% had asymptomatic, mild, or moderate disease.³

Most of the paediatric research in relation to SARS-CoV-2 and myocardial disease revolved around multisystem inflammatory syndrome in children (MIS-C), a compilation of symptoms that arise shortly after the acute phase of infection with SARS-CoV-2, with strong evidence of cardiac injury in a majority of these patients.⁴ One recent study of 186 patients with MIS-C found that 80% had cardiovascular involvement, including conditions such as coronary artery aneurysm, pericarditis, cardiac arrhythmia, and need for vasopressor support.5

In adults, many patients have shown evidence of continued cardiac effects past the acute phase of illness.⁶ These findings have led to recommendations for obtaining follow-up testing for adults planning to return to sports if they have symptomatic COVID-19 disease.⁷⁻⁹ However, in the paediatric population, there is a paucity of data to drive recommendations for follow-up testing, especially for the majority of children with asymptomatic or mild COVID-19.

This study focuses on children with a history of SARS-CoV-2 infection who had asymptomatic or mild COVID-19 not requiring hospitalisation and were subsequently evaluated by cardiology. It aims to add to the information known about the implications of SARS-CoV-2 on the paediatric heart, specifically in regard to the potential for coronary artery dilation, similar to what is seen in patients with MIS-C.

© The Author(s), 2023. Published by Cambridge University Press.



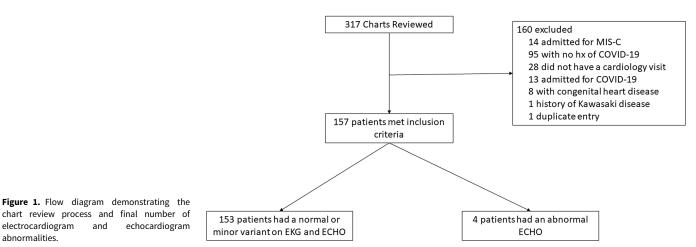

Methods

abnormalities

electrocardiogram

We identified patients through our COVID-19 institutional data repository which contains electronic patient data for all COVID-19 patients at our institution and through a search of the electronic medical record. We queried the electronic medical record for patients ≤ 18 years of age who were referred to paediatric cardiology due to a history of SARS-CoV-2 infection between 5/2020 and 4/2021. We identified patients if they had a COVID-19 test performed (polymerase chain reaction or antibody), a COVID-19 diagnosis (ICD10 U07.1), or mention of COVID-19 in the chief complaint of their cardiology visit. We excluded patients who did not have confirmatory COVID-19 testing (either polymerase chain reaction, antigen, or antibody), had been hospitalised for any disease related to SARS-CoV-2 including MIS-C, or who had a history of cardiac disease that could affect coronary artery dimension (i.e., Kawasaki disease), history of surgical correction of CHD involving the coronary artery, history of CHD unless fully repaired, and history of arteritis potentially involving the coronary artery. For eligible patients, we conducted a chart review with data extraction using REDCap¹⁰ (Research Electronic Data Capture), a secure web-based application used for database management. We collected information on the documented SARS-CoV-2 infection, including testing and symptoms, electrocardiogram and echocardiogram findings, and any additional laboratory test results available from either the paediatric cardiology visit or a preceding emergency department visit. Coronary artery dilation on echocardiogram was defined as the Boston Z-score greater than 2.0.11

Results

We reviewed 317 charts, yielding 157 patients who met inclusion criteria (Fig. 1). The mean age was 9.4 years (+/-5.4 years) with 87 (55%) males. Patients were generally healthy, with asthma and allergies being the most common comorbid medical conditions. We identified 84 (54%) patients having COVID-19 diagnosed via a positive antibody test, 50 (32%) via PCR, 2 (1%) via rapid antigen testing, and 21 (13%) with a positive test that was not defined further in the electronic medical record (Table 1). All patients underwent electrocardiogram and echocardiogram as part of their paediatric cardiology evaluation. We found 135 (86%) patients with a normal electrocardiogram and echocardiogram, or only a minor variant on electrocardiogram, while 22 (14%) patients had abnormalities on echocardiogram. Minor electrocardiogram abnormalities included findings of right or left axis deviation and /or first-degree atrioventricular block. We identified four patients with coronary artery dilation on echocardiogram and found additional abnormalities in eight patients consistent with known underlying heart disease or incidental findings such as mitral valve regurgitation or patent foramen ovale (Table 2).

Patients with coronary artery dilation are described in detail here: (1) a 7-year-old male had a history of mild symptomatic COVID-19 with borderline left main coronary artery dilation with a Z-score of 2.06. Although follow-up was recommended, he did not return.

(2) A 16-year-old male had positive surveillance Sars-CoV-2 serology without symptoms of COVID-19, with a dilated right coronary artery with a Z-score of 2.10. On 1-month follow-up from his original visit, he had no change in his coronary artery dilation.

(3) An 18-year-old male had a history of mild symptomatic COVID-19 with a dilated right coronary artery with a Z-score of 2.9, also found to have decreased myocardial strain on echocardiogram. Although follow-up was recommended, he did not return to paediatric cardiology, although he continues to receive primary care at our institution with no further concerns.

(4) An 8-year-old male had previously been seen by paediatric cardiology in February 2020 with a normal echocardiogram, including normal coronary artery dimensions, with a Z-score of -0.24. He was evaluated in April 2021 due to chest pain after mild symptomatic COVID-19 and was found to have new dilation of the left main coronary artery, with a Z-score of 2.60, confirmed on CT angiography (Fig. 2). He had a repeat echocardiogram in November 2021, showing normalisation of his coronary artery dimension with a Z-score of 1.9.

Discussion

Cardiac dysfunction is well defined in adult and children with moderate to severe COVID-19 and MIS-C. Cardiac manifestations of COVID-19 and MIS-C include myocardial inflammation, ventricular dysfunction, conduction abnormalities and arrhythmias, coronary artery dilation, symptomatic heart failure, and shock.^{2,5,12} Myocarditis has been described as the most common cardiac manifestation, stemming from direct myocardial injury from inflammation.^{2,13} Markers such as troponin and brain natriuretic peptide can document myocardial damage, help predict the severity of disease, and guide treatment.^{2,5,7} However, there is little to no information delineating the risk of cardiac complications from asymptomatic or mildly symptomatic COVID-19 infection in children, which comprise the majority of the paediatric cases.³

 Table 1. Clinical characteristics of patient population.

Average age, years	9.4 +/- 5.4	
Male, n	87 (55%)	
Race (as documented in the electronic medical record), n	Other	44 (28%
	Declined	42 (27%
	White	41 (26%
	Black or African American	14 (9%
	Asian	10 (6%
	Hispanic or Latino	5 (3%
	American Indian or Alaska Nation	1 (1%
COVID testing, n	Antibody positive	84 (54%
	Polymerase chain reaction positive	50 (32%
	Positive test, not otherwise defined	21 (13%
	Antigen positive	2 (1%
Past medical history, n*	Asthma/allergies	2
	Other (kidney disease, factor VII deficiency, and hydrocephalus)	1
	Cardiac anomaly (including repaired CHD)	
	Obesity	
	Autism spectrum disorder	
	Benign cardiac anomaly (patent foramen ovale and innocent murmur)	
	Leukaemia	
	Trisomy 21	
	Attention-deficit hyperactivity disorder	
Home medications, n*	Asthma/allergy medication	2
	Other	
	Medication for attention-deficit hyperactivity disorder	
	Immunosuppressants	
	Antihypertensive	
	Proton pump inhibitor	
	Aminocaproic acid	
	Oral contraceptive pills	
Electrocardiogram abnormalities, n	Absent	149 (95%
	Present	8 (5%
	Right axis deviation (3)	
	Left axis deviation (1)	
	Left ventricular hypertrophy (1)	
	First-degree atrioventricular block (1)	
	Left axis deviation with incomplete right bundle branch block (1)	
	Right ventricular hypertrophy (1)	
Echocardiogram abnormalities, n	Absent	137 (87%
	Present	22 (14%
	Other (10)	
	Consistent with prior disease (8)	
	Coronary artery anomalies (4)	

 $^{\star}\mathrm{n}$ does not equal 157 as some patients had more than one of the diagnoses.

Table 2. Details regarding four patients with coronary artery dilation.	g four patients with cor	onary artery dilation.			
COVID disease	Age (years) Gender	Gender	Echocardiogram finding	Z-score	Treatment
Mild	7	Male	Mild 7 Male Borderline left main coronary artery dilation 2.06	2.06	
Asymptomatic 16 Male Dilated	16	Male	Dilated right coronary artery 2.10	2.10	Aspirin
Mild	8	Male	left main coronary arte	2.60	
			* February of 2020 with electrocardiogram variant and normal echocardiogram (Z-score of -0.24)		
Mild	18	Male	Mild 18 Male Dilated right coronary artery, with strain	2.9 Aspirin	Aspirin

(**a**)

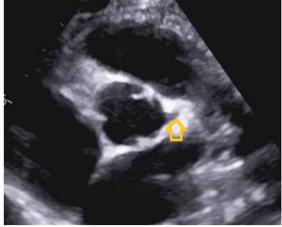

(**b**)

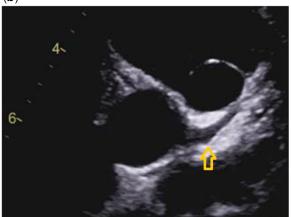

(**c**)

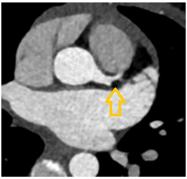

Figure 2. Cardiac imaging of patient with normal echocardiogram prior to COVID-19 infection and coronary artery dilation after **a**) normal left main coronary artery dimension (2.8 mm; z = 0) on routine echocardiogram 9 months before COVID-19 infection. **b**) Dilated left main coronary artery (4.2 mm; z=+2.6) 5 months after COVID-19 infection. c) CT angiography 10 days after B, showing dilated left main coronary artery (4.2 x 4.6 mm).

One of the most pressing questions for parents and paediatricians is the safety for children to return to regular activities, including competitive sports, following COVID-19 infection. As myocarditis has been found to be a complication of COVID-19 and myocardial injury and is more likely in severe cases of COVID or MIS-C, attention has centred on the possibility of myocarditis in patients with severe disease. The current

American Academy of Pediatrics guidelines stratify follow-up and work-up based on severity of illness and cardio-pulmonary symptoms.¹⁴ Cardiac clearance criteria for severe cases of COVID-19 and MIS-C mirror those recommended for other forms of myocarditis. ^{9,12,15} Return-to-play guidelines for mild COVID-19 infections are more informal, with no stated criteria for asymptomatic infection.

In this study, we found 4 of 157 (2.5%) children with a history of asymptomatic or mild COVID-19 disease without MIS-C to have some degree of coronary artery dilation. It is important to note that given the sample size, statistically it would be expected that 2.3% of this population would have a Z-score greater than 2, meeting the definition for coronary artery dilation. Although it may be too early to understand the future significance of this finding, these patients continue to follow with paediatric cardiology to determine whether there is progression or persistence of coronary artery dilation, development of coronary aneurysm, or development of late complications.

Most notable is patient 4, an 8-year-old male who had an echocardiogram demonstrating normal coronary artery dimensions prior to his COVID-19 infection. Approximately 10 months following his initial evaluation, and 5 months after he experienced mild symptomatic COVID-19, he had a paediatric cardiology evaluation for chest discomfort and was found to have dilation of the left main coronary artery, with a Z-score of 2.6, confirmed on CT angiography. On follow-up, he had improvement in the coronary artery dilation with a Z-score of 1.9. This course is in line with scant prior literature showing coronary artery dilation and resolution following MIS-C.¹⁶

Our study of a cohort of children with a history of asymptomatic or mild COVID-19 found an incidence of coronary artery dilation near expected for the general population. As mild and asymptomatic COVID-19 infection has become common in the paediatric population, routine echocardiographic surveillance does not appear to be feasible nor necessary. However, our report of mild coronary artery dilation following mild or asymptomatic COVID-19 in children may provide guidance for conservative management of similar cases in the future.

Acknowledgements. None.

Financial support. This research received no specific grant from any funding agency, commercial, or not-for-profit sectors.

Competing interests. None.

References

 NYC Health COVID 19: Data. https://www1.nyc.gov/site/doh/covid/covi d-19-data.page. Published 2021. Accessed July, 13, 2021.

- Kochi AN, Tagliari AP, Forleo GB, Fassini GM, Tondo C. Cardiac and arrhythmic complications in patients with COVID-19. J Cardiovasc Electrophysiol 2020; 31: 1003–1008.
- 3. Dong Y, Mo X, Hu Y, et al. Epidemiology of COVID-19 Among Children in China. Pediatrics 2020; 145.
- Jiang L, Tang K, Levin M, et al. COVID-19 and multisystem inflammatory syndrome in children and adolescents. Lancet Infect Dis 2020; 20: e276– e288.
- 5. Feldstein LR, Rose EB, Horwitz SM, et al. Multisystem inflammatory syndrome in US children and adolescents. N Engl J Med 2020; 383: 334–346.
- Puntmann VO, Carerj ML, Wieters I, et al. Outcomes of cardiovascular magnetic resonance imaging in patients recently recovered from coronavirus disease 2019 (COVID-19). JAMA Cardiol 2020; 5: 1265–1273.
- Wilson MG, Hull JH, Rogers J, et al. Cardiorespiratory considerations for return-to-play in elite athletes after COVID-19 infection: a practical guide for sport and exercise medicine physicians. Br J Sports Med 2020; 54: 1157–1161.
- Phelan D, Kim JH, Chung EH. A game plan for the resumption of sport and exercise after coronavirus disease 2019 (COVID-19) infection. JAMA Cardiol 2020; 5: 1085–1086.
- 9. Dores H, Cardim N. Return to Play After COVID-19: A Sport Cardiologist's View. Br J Sports Med 2020; 54: 1132–1133.
- Harris PA, Taylor R, Thielke R, Payne J, Gonzalez N, Conde JG. Research electronic data capture (REDCap)—a metadata-driven methodology and workflow process for providing translational research informatics support. J Biomed Inform 2009; 42: 377–381.
- Colan SD. Normal Echocardiographic Values for Cardiovascular Structures. Echocardiography in Pediatric and Congenital Heart Disease: From Fetus to Adult, Second Edition. John Wiley and Sons, Hoboken, NJ, 2016, pp 883–901.
- 12. Maron BJ, Udelson JE, Bonow RO, et al. Eligibility and disqualification recommendations for competitive athletes with cardiovascular abnormalities: task force 3: hypertrophic cardiomyopathy, arrhythmogenic right ventricular cardiomyopathy and other cardiomyopathies, and myocarditis: a scientific statement from the American heart association and American college of cardiology. J Am Coll Cardiol 2015; 66: 2362–2371.
- Wu EY, Campbell MJ. Cardiac manifestations of multisystem inflammatory syndrome in children (MIS-C) following COVID-19. Curr Cardiol Rep 2021; 23: 1–9.
- AAP updates guidance onr eturning to sports/activity after COVID-19. https://www.aappublications.org/news/2021/06/10/sportsguidance061021. Published June 10, 2021. Accessed July 13, 2021.
- Dean PN JL, Paridon SM. Returning To Play After Coronavirus Infection: Pediatric Cardiologists' Perspective. Expert Analysis Web site. https:// www.acc.org/latest-in-cardiology/articles/2020/07/13/13/37/returning-toplay after-coronavirus-infection. Published 2020. Accessed July 13, 2021.
- Farooqi KM, Chan A, Weller RJ, et al. Longitudinal outcomes for multisystem inflammatory syndrome in children. Pediatrics 2021; 148.