cambridge.org/cty

# **Brief Report**

**Cite this article:** Yamashita N, Harada M, and Moritake H (2023) Left atrial appendage aneurysm enlarged in the neonatal period. *Cardiology in the Young* **33**: 1433–1435. doi: 10.1017/S1047951122003985

Received: 23 October 2022 Accepted: 22 November 2022 First published online: 23 December 2022

#### **Keywords:**

Left atrial appendage aneurysm; neonate; fetal echocardiography

#### Author for correspondence:

Naoto Yamashita, Division of Pediatrics, Department of Developmental and Urological-Reproductive Medicine, Faculty of Medicine, University of Miyazaki, 5200 Kihara, Kiyotake, Miyazaki, 889-1692, Japan. Tel: +81-985-85-0989. E-mails: naoto\_yamashita@med.miyazaki-u. ac.ip (primary):

split.under.red.stalk.naoto716@gmail.com

# © The Author(s), 2022. Published by Cambridge University Press.



# Left atrial appendage aneurysm enlarged in the neonatal period

# Naoto Yamashita D, Masako Harada and Hiroshi Moritake

Division of Pediatrics, Department of Developmental and Urological-Reproductive Medicine, Faculty of Medicine, University of Miyazaki, Miyazaki, Japan

#### Abstract

We describe a newborn with a congenital left atrial appendage aneurysm. The aneurysm size did not change prenatally. However, it rapidly enlarged after birth. MRI was useful for assessing the aneurysm extent and exact size, and for diagnosis. Respiratory distress and feeding difficulties appeared, and surgery was performed. These symptoms disappeared post-operatively. The patient is alive without complications or recurrence.

#### **Case report**

Fetal echocardiography at 29 weeks of gestation revealed a large cystic mass (29 × 14 mm) on the left side of the main pulmonary artery (Fig 1a). There was no growth of the mass during the fetal period. At birth (39 weeks' gestation, 2964 g, male), the newborn was asymptomatic and clinical examination was unremarkable. Chest radiography revealed cardiomegaly with a more prominent left heart border. Electrocardiogram showed sinus rhythm with a normal axis. On day 2, transthoracic echocardiography showed a cyst size of  $39 \times 26$  mm, and the cyst was considered a pericardial type. There were no other intracardiac abnormalities, and cardiac function was normal. MRI on day 8 revealed a cyst size of  $46 \times 26 \times 25$  mm, suggestive of enlargement. However, no thrombus formation was identified. The patient was asymptomatic and kept on observation. At day 20, respiratory distress and feeding difficulties appeared. Dynamic contrast-enhanced MRI showed further cyst enlargement to  $50 \times 34 \times 27$  mm (Fig 1b) and connection to the left atrial appendage in the arterial phase (Fig 1c). Colour Doppler echocardiography also revealed blood flow originating from the left atrium (Fig 1d). The cyst was diagnosed as a left atrial appendage aneurysm. On cardiac CT, the left atrial appendage aneurysm extended anterosuperiorly to the heart and compressed the pulmonary artery, with mild-moderate pulmonary stenosis (Fig 1e).

Blood tests showed normal D-dimer levels ( $0.7 \mu g/mL$ ) but elevated brain natriuretic peptide (265 pg/mL). The patient was recommended for surgery because of the rapid cyst enlargement and symptoms of cardiac failure. Surgery was performed on day 29 via a median sternotomy under cardiopulmonary bypass. Intraoperatively, there was an intact pericardium, while the huge aneurysm compressed the main pulmonary artery. The aneurysm was larger than the left ventricle. No thrombus was detected within the aneurysm and the aneurysm was completely resected ( $65 \times 35 \times 30 \text{ mm}$ ) (Fig 2a). His pre-operative symptoms, including respiratory distress and feeding difficulties, improved. Histopathologically, the three-layered structure of the left atrial appendage aneurysm (similar to that of the left atrial appendage) was retained, but the atrial wall had a thin myocardial layer accompanied by myxoid degeneration (Fig 2b, c). There was no evidence of specific inflammation or malignancy. No post-operative complications were observed. Post-operatively, his symptoms improved completely. Follow-up echocardiography at 12 months after surgery showed no evidence of recurrence.

### Discussion

Congenital left atrial appendage aneurysm is rare, with approximately 50 congenital left atrial appendage aneurysm cases (including several cases diagnosed during the fetal period) previously reported. Although asymptomatic patients are sporadically diagnosed during adulthood,<sup>1</sup> there are no reports of rapid left atrial appendage aneurysm enlargement and symptomatic features in the neonatal period, or of cardiac failure symptoms associated with left atrial appendage aneurysm sizes of approximately 30 mm<sup>2–4</sup>, while the aneurysm in the present case was nearly twice as large. With rapid left atrial appendage aneurysm enlargement, the circulatory blood volume decreased and the main pulmonary artery was compressed. Thus, the heart failure symptoms (i.e., respiratory distress and feeding difficulties) were likely a result of the left atrial appendage aneurysm enlargement, which is supported by the improvement in heart failure symptoms after left atrial appendage aneurysm resection.



**Figure 1.** (*a*) Three-vessel view on fetal echocardiography at 34 weeks' gestation revealed a large cystic mass on the left side of the main pulmonary artery. (*b*) MRI confirmed post-natal enlargement of the aneurysm. (*c*) Contrast-enhanced MRI revealed that the aneurysm was connected to the left atrial appendage. (*d*) Transthoracic echocardiography view showing a large aneurysm arising from the left atrial appendage. (*e*) Left atrial appendage aneurysm (LAAA) on CT images. The LAAA extended anterosuperiorly to the heart, excluding the pulmonary artery. SVC = superior vena cava; AO = aorta; MPA = main pulmonary artery; An = aneurysm; LA = left atrium.

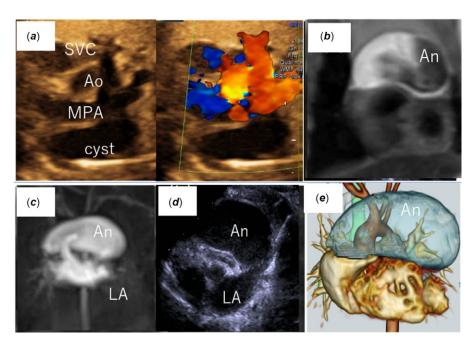

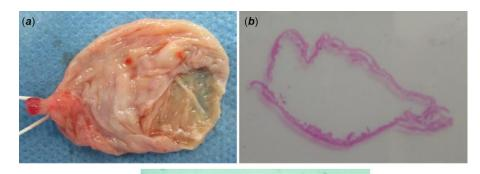

(C)

**Figure 2.** (*a*) Surgical removal of the left atrial appendage aneurysm (LAAA). The connection to the left atrium was ligated (size =  $65\times35\times30$  mm). (*b*, *c*) Haematoxylin and eosin-stained section of the aneurysm. Histopathology of the atrial wall showed a thin myocardial layer, accompanied by myxoid degeneration. There were no areas of tissue loss, and similar changes were seen throughout the circumference (c, ×400 magnification).

Transthoracic echocardiography is considered an adequate and primary method for left atrial appendage aneurysm detection. However, in our case, the mass was found by fetal echocardiography and was misidentified as a cyst. By contrast, MRI is important for assessing giant left atrial appendage aneurysms, overall aneurysm spread (i.e., by accurate size measurement), the presence of thrombi, and in ruling out a differential diagnosis.<sup>5</sup> In the present case, dynamic contrast-enhanced MRI showed enhancement in the arterial phase and continuity with the left atrium, which contributed to the definitive diagnosis. Interestingly, stasis maps provided by 4D flow <u>Cardiovascular</u> <u>MRI</u> were reported to provide objective information in therapeutic decision-making.<sup>6</sup> Congenital left atrial appendage aneurysms can be intrapericardial (associated with an intact pericardium) or extrapericardial (associated with pericardial defects). The intrapericardial type is thought to be caused by congenital abnormalities in the left atrial wall and/or appendage.<sup>7</sup> The congenital form arises from dysplasia of the musculi pectinati and related atrial muscle bands. Acquired forms often occur in association with conditions leading to elevated left atrial pressure, including organic mitral valve diseases. In the present case, pathological examination revealed no epicardial defect, an intrapericardial type left atrial appendage aneurysm, and marked thinning in part of the atrial muscle, accompanied by myxoid degeneration. There was no evidence of inflammation, abnormal muscle bundles, or degeneration. Increased blood flow after birth may have contributed to thinning of the left atrial appendage. Further enlargement of the left auricular mass may have also caused aneurysm wall thinning, creating a vicious cycle that facilitated further aneurysm enlargement.

In rare cases, mitral regurgitation or cardiac tamponade in the neonatal period due to left ventricular compression can occur.<sup>8</sup> Thus, careful follow-up with consideration for early surgery is required. In the present case, surgery was chosen because of the rapid aneurysm enlargement and symptoms of heart failure. During the operative period (including anaesthesia), we had concerns over potential circulation failure following left atrial appendage aneurysm excision. However, his vital signs were stable and cardiac failure symptoms resolved post-operatively. Resection through a median sternotomy during cardiopulmonary bypass is a safe method.<sup>9</sup>

## Conclusion

Congenital left atrial appendage aneurysm, which can be observed during the fetal period, may rapidly enlarge after birth and requires follow-up, even if asymptomatic. MRI may be useful for accurate left atrial appendage aneurysm size assessment. Because the only effective treatment is surgery, the timing of surgery must be comprehensively determined.

Acknowledgements. We thank Edanz (https://jp.edanz.com/ac) for editing a draft of this manuscript.

Author contributions. N.Y., M.H., and H.M. participated in clinical data collection. H.M. critically reviewed the manuscript and supervised the study. N.Y. wrote the manuscript. All authors read and approved the final manuscript. **Financial support.** This research received no specific grant from any funding agency, commercial, or not-for-profit sectors.

#### Conflicts of interest. None.

Ethical standards. This study was exempted from ethical approval procedures because it was a case report of a single patient. Written informed consent was obtained from the parents for publication.

#### References

- 1. Aryal MR, Hakim FA, Ghimire S, et al. : left atrial appendage aneurysm: a systematic review of 82 cases. Echocardiography 2014; 31: 1312–1318.
- 2. Fountain-Dommer RR, Wiles HB, Shuler C, et al. Recognition of left atrial aneurysm by fetal echocardiography. Circulation 2000; 102: 2282–2283.
- Sahin DA, Vefa YS, Ozkan M. A rare giant congenital left atrial appendage aneurysm in a 1-day-old newborn. Echocardiography 2018; 35: 757–759.
- Strecker T, Koch A, Schild RL, et al. Giant compressive aneurysm of left auricle in a 1-Day-old neonate. Criculation 2006; 114: 511–512.
- Oz A, Oguz B, Karcaaltincaba M, Yilmaz M, Haliloglu M. Incidentally detected congenital giant left atrial appendage aneurysm in a child: MRI findings. JBR-BTR 2014; 97: 30–32.
- Pradella Manurice. Blood flow dynamic in a giant left atrial appendage aneurysm visualized by 4D-Flow CMR. JACC: Case Reports 2021; 3: 1924–1929.
- Cho MJ, Park JA, Lee HD, Choo KS, Sung SC. Congenital left atrial appendage aneurysm diagnosed by fetal echocardiography. J Chin Ultrasound 2010; 38: 94–3896.
- Mansour E, Aldousany A, Arce O, Subramanian S, Ashraf MH. Recurrent congenital left atrial aneurysm in a newborn. Pediatr Cardiol 1998; 19: 165–167.
- Sankhyan LK. A novel technique of repair of congenital left atrial appendage aneurysm using bovine pericardial patch. J Integr Cardiol 2019; 1: 3–7.