

Neuroimaging Highlight

Rare Cortical and Intraparenchymal Epidermoid Cyst within the Right Occipital Lobe

Lauren M. Webb¹, Terry C. Burns², Pingchuan Zhang³ and Ugur Sener¹

¹Mayo Clinic, Department of Neurology, Rochester, MN, USA, ²Mayo Clinic, Department of Neurologic Surgery, Rochester, MN, USA and ³Mayo Clinic, Department of Laboratory Medicine and Pathology, Rochester, MN, USA

(Received 20 December 2022; date of acceptance 27 December 2022; First Published online 5 January 2023)

A 13-year-old boy with accelerated growth underwent brain MRI for pituitary assessment, which incidentally demonstrated a non-enhancing, T2-hyperintense right occipital lesion (Figure 1A). No diffusion-weighted imaging (DWI) sequences were obtained, and the lesion was thought to represent encephalomalacia. Five years later, he developed left visual field difficulties and repeated MRI-identified lesional growth (Figure 1B) with high DWI (Figure 1C) and low apparent diffusion coefficient (ADC) signal (Figure 1D).

The differential diagnosis for a diffusion-restricting cortical lesion is broad and includes acute ischemic stroke, abscess, demyelination, Creutzfeldt Jakob disease, encephalitis, and epidermoid cyst. ^{1,2} Our patient underwent resection of the right occipital lobe lesion. Histopathology revealed keratin encapsulated by squamous epithelium, consistent with an epidermoid cyst (Figure 2).³

Intracranial epidermoid cysts comprise 1% of primary intracranial tumors and are derived from ectodermal inclusions during neural tube closure. They are usually present in middle age due

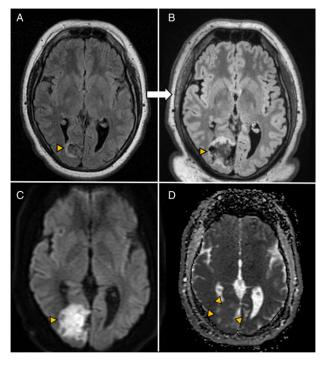

Figure 1: Brain MRI findings of an epidermoid cyst. (A) Initial T2-weighted FLAIR MRI demonstrating a right occipital lobe, nonenhancing, T2-hyperintense lesion (arrowhead). (B) 3D-weighted FLAIR MRI showing the lesion's growth after 5 years (arrowhead). (C) DWI MRI revealing diffusion restriction of the lesion (arrowhead). (D) ADC MRI demonstrating lesion hypointensity (arrowheads).

Corresponding author: Ugur Sener, Mayo Clinic, 1st St. SW, Rochester, MN 55905, USA. Email: Sener.Ugur@mayo.edu
Cite this article: Webb LM, Burns TC, Zhang P, and Sener U. (2024) Rare Cortical and Intraparenchymal Epidermoid Cyst within the Right Occipital Lobe. The Canadian Journal of Neurological Sciences 51: 147–148, https://doi.org/10.1017/cjn.2022.351

® The Author(s), 2023. Published by Cambridge University Press on behalf of Canadian Neurological Sciences Federation

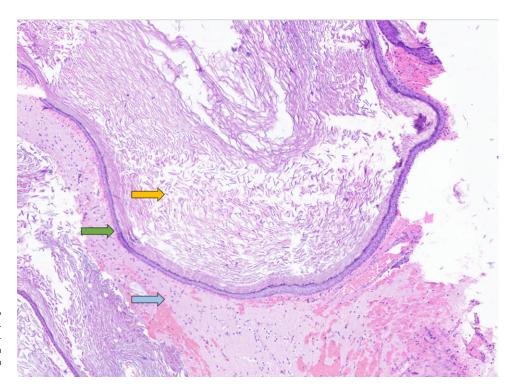

Figure 2: Epidermoid cyst pathology. Pathology image (magnification x4) of the intracranial epidermoid cyst, demonstrating keratin debris (yellow arrow), lined by squamous epithelium (green arrow), surrounded by brain parenchyma (blue arrow).

to the mass effect on adjacent structures.⁴ Intracranial epidermoid cysts most commonly occur at the cerebellopontine angle or in the parasellar region.^{3,5} A cortical location of an intracranial epidermoid cyst, as in our patient's case, is very rare. The presence of diffusion restriction on MRI helped narrow our differential diagnosis.

The MRI signal intensity of the epidermoid cyst is variable due to its composition of keratin and lipids.³ There is usually no associated edema.³

Total surgical excision is the mainstay of treatment for intracranial epidermoid cyst.⁵ Recurrence is not uncommon, but growth is usually slow over many years.⁴ Our patient is currently doing well, and his left visual field vision is improved.

Disclosures. The authors have no conflicts of interest to disclose.

Statement of authorship. L.W. reviewed the medical record and drafted the manuscript. T.B. is the neurosurgeon who cared for the patient, resected the epidermoid cyst, and provided critical review of the manuscript. P.Z. assessed the pathology of the lesion, confirmed the diagnosis pathologically, and provided the histopathology image. U.S. cared for the patient as his neuro-

oncologist, conceptualized the case as an educational opportunity for other clinicians, and provided a critical review of the manuscript.

References

- Schembri M, Grech R. Interhemispheric epidermoid cyst. BMJ Case Rep. 2015;2015:bcr2015213393. doi: 10.1136/bcr-2015-213393
- Sheerin F, Pretorius PM, Briley D, Meagher T. Differential diagnosis of restricted diffusion confined to the cerebral cortex. Clin Radiol. 2008;63:1245–53. doi: 10.1016/j.crad.2007.12.018.
- Kaido T, Okazaki A, Kurokawa S, Tsukamoto M. Pathogenesis of Intraparenchymal Epidermoid Cyst in the Brain: a case report and review of the literature. Surg Neurol. 2003;59:211–216. doi: 10.1016/s0090-3019(02)01042-x
- Gaillard F, Haouimi A, Weerakkody Y, et al. Intracranial epidermoid cyst. Reference article, Radiopaedia.org. Available at: https://doi.org/10.53347/ rID-1293; accessed December 20, 2022.
- Kachhara R, Bhattacharya RN, Radhakrishnan VV. Epidermoid cyst involving the brain stem. Acta Neurochir (Wien). 2000;142:97–100. doi: 10.1007/s007010050013.