



Description of four cases of male genital schistosomiasis (MGS) in children and adolescents, with a scoping review

Review Article

Cite this article: Richter J, Kayuni SA, Stothard JR, Ramarakoto CÉ, Lindner AK, Fusco D, Feldmeier H, Bustinduy AL, Friedman JF (2025) Description of four cases of male genital schistosomiasis (MGS) in children and adolescents, with a scoping review. *Parasitology*, 1–10. <https://doi.org/10.1017/S0031182025000241>

Received: 22 November 2024

Revised: 10 February 2025

Accepted: 11 February 2025

Keywords:

adolescents; children; hydrocele; hypogonadism; male genital schistosomiasis; minors; *Schistosoma*; schistosomiasis; testicular masses; ultrasound

Corresponding author: Joachim Richter;

Email: jockelri@gmail.com

Joachim Richter^{1,2} , Sekeleghe A. Kayuni³, J. Russell Stothard³ , Charles Émile Ramarakoto⁴, Andreas K. Lindner¹, Daniela Fusco⁵, Hermann Feldmeier⁶, Amaya L. Bustinduy⁷ and Jennifer F. Friedman⁸

¹Institute of International Health, Global Health Center, Charité Universitätsmedizin, Corporate Member of Free University and Humboldt University and Berlin Institute of Health, Berlin, Germany; ²Centre for Tropical and Travel Medicine, Swiss Tropical and Public Health Institute, Basel, Switzerland; ³Department of Tropical Disease Biology, Liverpool School of Tropical Medicine, Liverpool, UK; ⁴Epidemiology Unit, Institut Pasteur, Antananarivo, Madagascar; ⁵Implementation Research Group, Bernhard Nocht Institute for Tropical Medicine, Hamburg, Germany; ⁶Institute of Microbiology, Charité Universitätsmedizin, Corporate Member of Free University and Humboldt University and Berlin Institute of Health, Berlin, Germany; ⁷Department of Clinical Research, Faculty of Infectious and Tropical Diseases, London School of Hygiene and Tropical Medicine, London, UK and ⁸Lifespan Center for International Health Research (CIHR), Department of Pediatrics, Warren Alpert Medical School of Brown University, Providence, RI, USA

Abstract

We present four cases of male genital schistosomiasis (MGS) within children and adolescents opportunistically encountered as part of a wider screening programme for imported schistosomiasis in Germany and community outreach screening in Mali. Such genital manifestations in young children and adolescents are often overlooked but can include hydrocele, hypogonadism, varicocele, cutaneous granulomata on the penis and scrotum, echogenic spots in the prostate and the epididymis, alongside testicular masses. Though these cases appear sporadic, from our scoping literature review, they draw fresh attention on MGS in young children and highlight wider confusion with other congenital, neoplastic and infectious disease. These might include an insufficient closure of the tunica vaginalis, malignancies or lymphatic filariasis. Frequently haematuria is not present. One typical sign indicating MGS in adults, i.e. haemospermia is not present before puberty. Another reason of missing MGS cases may be that screening with scrotal or transabdominal ultrasonography are not easily accepted unless the reason for it is not extensively explained beforehand and that transabdominal ultrasonography is less sensitive for revealing prostatic lesions than transrectal ultrasonography.

Introduction

Schistosomiasis is a neglected parasitic infection caused by blood fluke trematodes of the genus *Schistosoma*. Four out of six *Schistosoma* species pathogenic to humans have been described as being capable of inducing disease sequelae within the genital tract: *S. haematobium*; causing urogenital schistosomiasis, *S. mansoni*, *S. intercalatum*, and *S. japonicum*; mainly causing intestinal and hepatosplenic schistosomiasis (Lee et al., 2000; Shekhar et al., 2000; Yu et al., 2013; Bustinduy et al., 2023). Recently, the zoonotic species *S. matthei* has also been found to cause human genital schistosomiasis (Kayuni et al., 2024). Globally, approximately 240 million people are infected (about 90% living in sub-Saharan Africa) (WHO 2020). Health complications arising from genital schistosomiasis have been more and more acknowledged, especially those occurring in women (Abul Kahir et al. 1980; Richter et al., 1995, 1996, 2008; Kjetland et al., 1996; Helling Giese et al., 1996a; Helling-Giese et al., 1996b; Poggensee et al., 1998; Schanz et al., 2010; Christinet et al., 2016; Kayuni et al. 2020; Kayuni et al., 2024; World Health Organization, 2020; Bustinduy et al., 2022; Fusco et al., 2022; Kutz et al., 2023; Shanaube et al., 2024). However, little is known about the frequency of genital manifestations of schistosomiasis in younger children and adolescents, particularly in males. To shed light on the latter, we report on four cases of MGS in male children and adolescents, and place these cases within a wider appraisal of available literature.

© The Author(s), 2025. Published by Cambridge University Press. This is an Open Access article, distributed under the terms of the Creative Commons Attribution licence (<http://creativecommons.org/licenses/by/4.0>), which permits unrestricted re-use, distribution and reproduction, provided the original article is properly cited.

Ethical considerations

Mandatory routine infectious and parasitic diseases screening of unaccompanied minor refugees (UMR) arriving in Berlin is performed at the Institute of Tropical Medicine and International Health of Charité – Universitätsmedizin Berlin, and previous findings have been described in detail elsewhere (Theuring *et al.*, 2016).

Case reports

Case 1

A 4-year-old boy, son of German volunteers living in Tanzania for 2 years, had intermittent non-febrile bloody diarrhoea for 5 months. After returning to Germany he was examined and presented with a painless swelling of the scrotum and livid skin discoloration, with congestion of the dorsal vein of the penis, accompanied by tenderness and swelling of two inguinal lymph nodes. At interview the parents recalled that he used to play near a river in Tanzania; they remembered no trauma. The diagnosis of schistosomiasis was confirmed by faecal microscopy, where viable ova of *S. mansoni* were found. Urinary sediment was normal;

Schistosoma ova were not detected by microscopy of urine collected over 24 h with the whole volume filtered through microfilters (Nucleopore, Corning, Acton, USA). A differential white blood cell count showed eosinophilia (10%, 600 μL^{-1}). Serology for anti-*Schistosoma* antibodies (anti-adult worm antibodies, an immune-haemagglutination assay) was highly positive. Amoebiasis, filariasis, toxocariasis and urogenital tuberculosis were excluded by clinical, parasitological, serological and ultrasonography means and antigen testing for *Wuchereria bancrofti* (Amaral *et al.*, 1994, Chung *et al.*, 1997, Weil *et al.*, 1997). On abdominal ultrasonography, he had nonspecific hepatosplenomegaly, as encountered in the early stages of the disease (Barata *et al.*, 1999) but without typical signs of schistosomal hepatic fibrosis (Richter *et al.*, 1992). No abnormalities of the urinary tract were detected (Niamey Working Group, 2000). Scrotal ultrasonography showed an echo-free fluid in the scrotum; the testis, epididymis, prostate and seminal vesicles were normal (Figure 1). A consultant paediatric urologist interpreted these findings as due to a patent processus vaginalis and recommended surgical division of the processus. However, more invasive investigations were declined by the boy's parents because we suspected a causal relation between schistosomiasis and the boy's hydrocele. He was treated with one standard dose

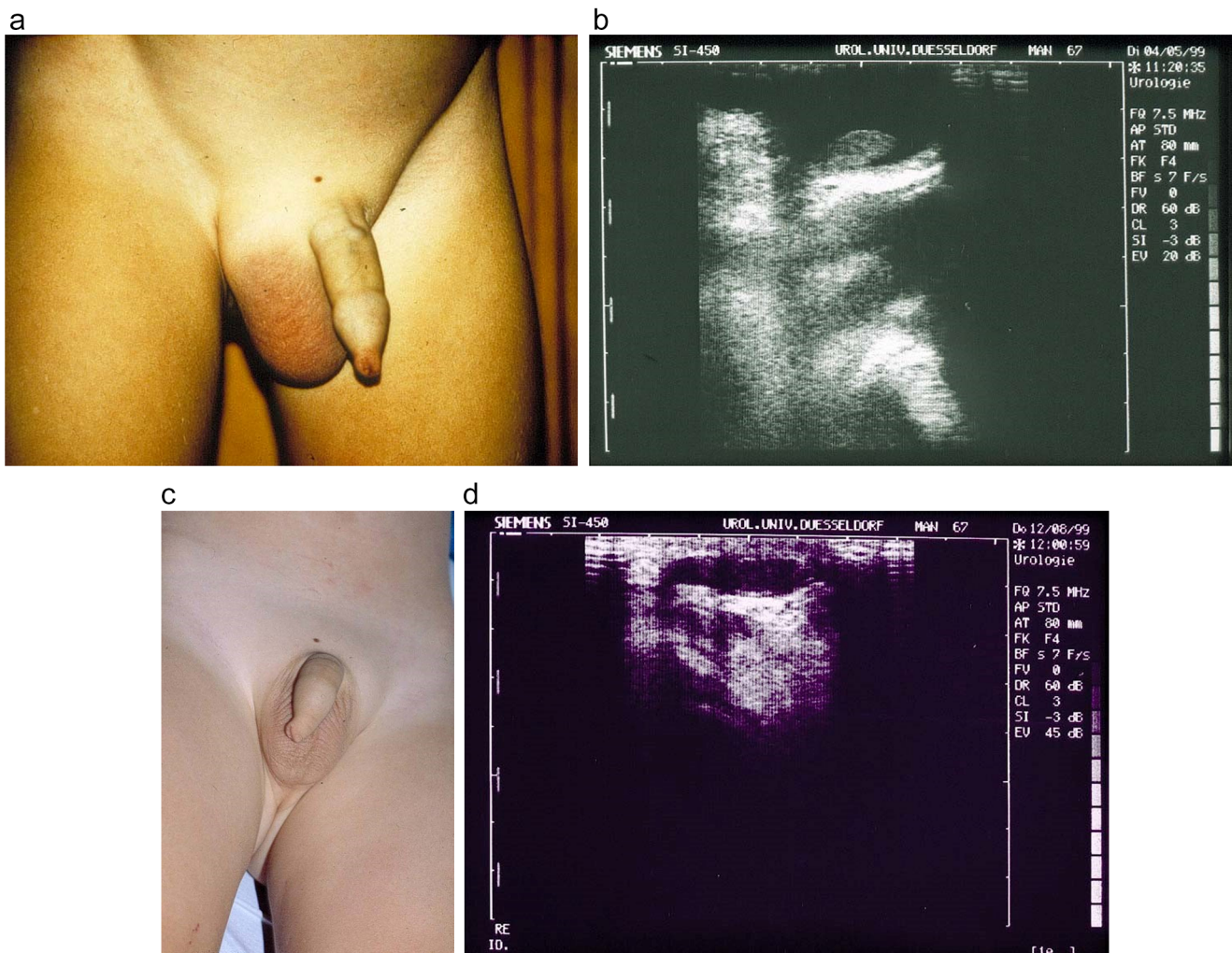

Figure 1. Two-year-old German boy with *Schistosoma mansoni* infection, who had grown up in Kenya and Tanzania. Scrotal swelling and ultrasonography showing hydrocele before (1a, 1b) and six weeks after praziquantel (1c, 1d).

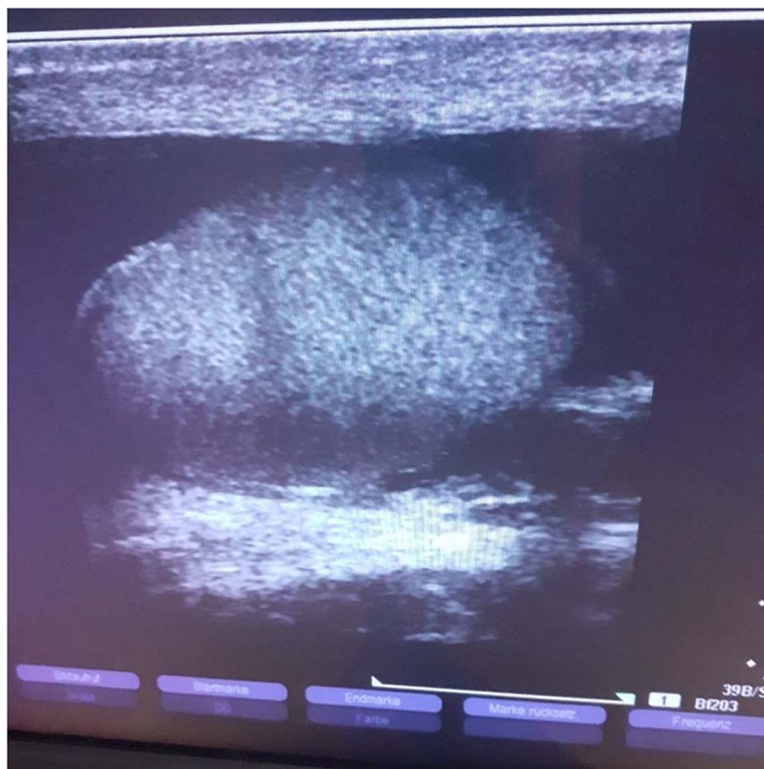

Figure 2. Scrotal ultrasonography of a 17-year-old Fulani refugee from Guinea Conakry with *Schistosoma mansoni* infection. Right testis immersed in anechoic scrotal fluid.

of praziquantel at 40 mg kg^{-1} and surgery was postponed. The treatment was repeated at the same dose over 2 days 8 weeks later, owing to the detection of viable ova still being excreted in the stool; 16 weeks after therapy *Schistosoma* ova were absent in the faeces. The hydrocele had disappeared and remained so during the following 12 months, when the boy was last reviewed.

Case 2

Unaccompanied minor refugees are routinely screened in our out-patient clinic. Here, we attended a 17-year-old male Fulani adolescent from Sierra Leone. He had been treated successfully for disseminated tuberculosis a year earlier. At his presentation in our OPD, his differential blood count revealed an eosinophilia of 1.1 nl^{-1} (norm < 0.5) and IgE was increased to 4646 ku l^{-1} (norm < 100). Serology revealed positive antibodies against filariae, *Strongyloides stercoralis* and schistosomes. Microscopy of microfiltered urine collected during 24 h did not reveal the presence of helminths or their ova. Microscopy of four skin snips and of anticoagulated full blood microfiltered through a nuclepore filter at lunchtime and after provocation with di-ethyl-carbamazine were all negative. Microscopy of enriched fresh stool samples for helminth larvae according to the Baermann method was negative for worm larvae but instead, ova of *S. mansoni* were found. The patient was initially seen by a female doctor. At the second visit he asked for being seen by a male doctor because he was ashamed to report a recurrent scrotal swelling with disappearance of his penis inside the swollen scrotum. Ultrasonography of the scrotum revealed a hydrocele of the right scrotum and to a lower degree of the left side (Figure 2). Adult filariae ('filarial dance sign') were not detected in the scrotal lymphatics (Al-Saeed et al., 1994). Therapy with ivermectin $200 \mu\text{g kg}^{-1}$ was given and repeated after two weeks followed by praziquantel three doses of 40 mg kg^{-1} body



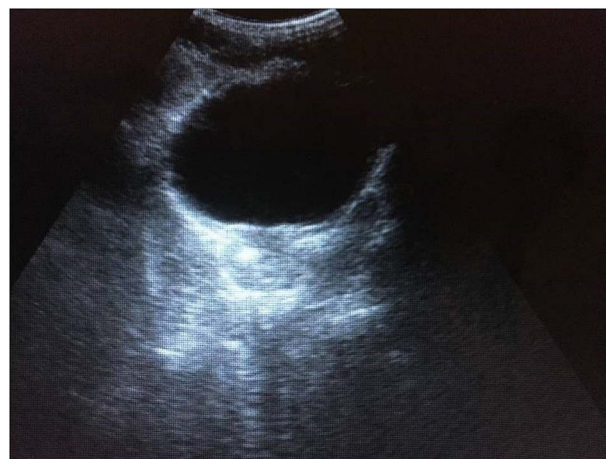

Figure 3. Hyperechoic spot in the prostate of a 12-year-old boy from Mali with *S. haematobium* infection.

weight. Since during the 12 months following antiparasitic therapy the hydrocele persisted, surgical therapy was performed in order to completely cure his hydrocele.

We cannot exclude that the aetiology of hydrocele in his case was multifactorial. He had been cured in the past from disseminated tuberculosis and had probably been previously infected by filariae as proven by positive antibodies against filariae. The moment he was attended in our service, he suffered from active schistosomiasis. Anti-helminthic alone was not sufficient for curing his hydrocele, so that we opted for additional surgical therapy which was finally successful. The patient was well until three years later, when he was last reviewed.

Case 3

During a training course on ultrasonography in urinary schistosomiasis in Mali 25 children were selected, 13 of whom (52%) excreted ova of *S. haematobium* in urine. Among the children one 12-year-old boy was identified by ultrasonography who presented a hyperechogenic spot measuring $7 \times .4 \times 4$ mm in the right prostate lobe (Figure 3). Microfiltration of noon urine revealed a quantitative egg excretion of 11 eggs/10 ml urine. Findings of seminal vesicles, urethers and kidneys were unremarkable. The patient was treated by praziquantel with a single standard dose of 40 mg kg^{-1} body weight. The patient was lost to follow-up.

Case 4

This case was seen among other minor refugees to Germany from Guinée Conakry, presenting with a hydrocele which reversed after three doses of praziquantel at 40 mg kg^{-1} . Details are described in Table 1.

Literature search

Literature search was performed in several data bases including PubMed, Medline, Cochrane, Google scholar and Embase with the search terms 'Male genital schistosomiasis AND child, children' and 'Male genital schistosomiasis AND adolescent/adolescents'. The selection process of eligible publications is shown in.

Discussion

The importance of genital manifestations in women and men has been increasingly acknowledged during the last 30 years (Richter *et al.*, 1995, 1996, 2008; Kjetland *et al.*, 1996; Helling Giese *et al.*, 1996a; Helling-Giese *et al.*, 1996b; Leutscher *et al.*, 2005; Schanz *et al.*, 2010; Christinet *et al.*, 2016; Kayuni *et al.*, 2018; World Health Organization, 2020; Bustinduy *et al.*, 2022; Fusco *et al.*, 2022; Kutz *et al.*, 2023; Shanaube *et al.*, 2024).

However, knowledge on the importance of genital schistosomiasis in children and adolescents is scarce although genital schistosomiasis in a young boy has been described for the first time by Madden already in 1911. (Madden, 1911; Feldmeier *et al.*, 1995; Bustinduy *et al.*, 2022; Aribodor *et al.*, 2024). There has never been a systematic investigation on the importance of genital manifestations at a young age. We came across four cases; two of them observed during health screening of unaccompanied minor refugees to Germany. To our knowledge, our case 1 is the youngest case of genital schistosomiasis age ever reported in the literature (Richter *et al.*, 2002). Another case of penile schistosomiasis has been reported to one of our authors (B. Quire personal communication to AL Bustinduy). Surprisingly, besides our cases, we have found only other 23 cases published worldwide since 1911. Other publications on patient series with MGS have been published but it is not possible to understand from the publications whether or not minors included in the cohorts had MGS manifestations (Alves *et al.*, 1955; Gelfand *et al.*, 1940; De Souza *et al.*, 2004; Aminu *et al.*, 2023; Mohammed *et al.*, 2007; Ramarokoto *et al.*, 2008; Msyamboza *et al.*, 2010; Percheron *et al.*, 2024). The relative scarcity of cases published in the literature points at

underreporting. One possible reason is that only a minority of patients present with haematuria. In our case series, only 3/27 (11.11%) cases reported haematuria. Another indicative sign of MGS, i.e. haematospermia and changes of the consistence of ejaculate cannot be investigated before puberty (Corachan *et al.*, 1994; McKenna *et al.*, 1997; van Delft *et al.*, 2007). A third reason is possibly that MGS may occur without the presence of schistosome ova in urine (Richter *et al.*, 2002; van Delft *et al.*, 2007). A fourth reason may possibly be that the condition is not well known to urologists. 24/27 (88.89%) cases of our series were diagnosed by accident when another cause was suspected such as a malignancy (see Table 1). Even in endemic countries urologists usually do not connect genital problems with schistosomiasis and even less so, when it occurs in children or adolescents. In endemic countries, hydrocele is most frequently ascribed to filariasis. Interestingly, contrary to current notions, in an Egyptian and In a Sudanese case series on histopathological samples collected during scrotal surgery, schistosomiasis was the cause of scrotal swellings more frequently than filariasis (Abdel Wahab *et al.*, 1981; Malik *et al.*, 1982). A fifth possible biasing cause is the fact that the patients and their parents are ashamed of their condition which, on the other hand, appears to be painless and not immediately threatening. In fact, in our cases with hydrocele, the patients had never reported spontaneously their ailment to the medical staff at the first visit and mostly asked later to be seen by a male doctor.

In adults, genital involvement is particularly frequent condition in infections by *S. haematobium* and to a lesser extent *S. intercalatum* (Corachan *et al.*, 1987; Picaud *et al.*, 1990; Jusot *et al.*, 1997; Leutscher *et al.*, 2000; van Delft *et al.*, 2007; Ramarokoto *et al.*, 2008; Kayuni *et al.*, 2018) but genital schistosomiasis has been reported to occur also in *S. mansoni*, *S. japonicum* and *S. matthei* infections (Kayuni *et al.*, 2024; Steinberger *et al.*, 1975; Armbrust, 1951; Steinberger *et al.*, 1975; Bambirra *et al.*, 1986; Lee *et al.*, 2000; Shekhar *et al.*, 2000; de Souza Alves *et al.*, 2004; Cassio Saito *et al.*, 2004; Neto *et al.*, 2004; Lopes *et al.*, 2007a, 2007b; Ricosse *et al.*, 1980; Schwartz *et al.*, 2002).

Another particular genital manifestation of schistosomiasis had been addressed by Brandt *et al.* (2003): severe hepatosplenic schistosomiasis may be associated with hypogonadism and, after porto-systemic collaterals have evolved or been surgically created, with varicocele. Specifically, hypogonadism and retarded sexual development as a manifestation of schistosomiasis which is not systematically explored (Brandt *et al.*, 2003; Jatsa *et al.*, 2022).

The frequency of the diagnosis of genital schistosomiasis depends also on the diagnostic method. In autopsy digest methods are far more sensitive than histology for detecting schistosome ova (Edington *et al.*, 1975). For detecting scrotal abnormalities scrotal ultrasonography has to be done. In screening programmes, a subject who does not think to have involvement of the scrotal organs is not likely to easily accept scrotal ultrasonography. Examination by transrectal ultrasonography is more sensitive for detecting prostatic lesions than transabdominal ultrasonography (Vilana *et al.*, 1997; Al Saeed *et al.*, 2003). On the other hand, transrectal ultrasound is usually not applied in children, more time consuming than transabdominal ultrasound alone and is probably not that easily accepted in a field context where privacy is not that easily felt to be warranted.

Table 1. Reports on genital schistosomiasis in male children and adolescents

First author/year	Country of infection	No. of patients	Age of patients (years)	<i>Schistosoma</i> species	Disease manifestation	Clinical suspicion/accidental finding?	Haematuria	Urine microscopy for ova	Diagnosis by	Therapy	Outcome
Richter <i>et al.</i> /2002	Tanzania	1	4	<i>S.m.</i>	Hydrocele, tender swelling of inguinal lymphnodes, congestion of vena dorsalis penis, hepatosplenomegaly	Processus vaginalis/y	No	Neg	Ova in stool		
		PZQ 40 mg kg ⁻¹ , 3 doses									Complete recovery after 6 weeks
Ze Ondo <i>et al.</i> /2014	Senegal	1	6	<i>S.h.</i>	Hard local swelling (granulomatous mass) of the testicle and small hypopigmented lesion on the scrotum	Tumour/y	No	Neg	Histology	Excision, PZQ 40 mg kg ⁻¹	Complete recovery
Lukacz <i>et al.</i> /1989	Hungary ex Egypt, Sudan?	1	7	<i>S.h.</i>	Testicular tumour mimicking malignancy	Malignancy/y	No	NA	Histology	Excision	Not reported
Gelfand <i>et al.</i> /1940	Zimbabwe	1	8	<i>S.h.</i>	Left testicular swelling (schistosomal orchitis with hydrocele)	Tumour/y	No	Not done	Histology	Surgery	Not reported
Rambau <i>et al.</i> /2011	Tanzania	1	9	<i>S.h.</i>	Painful scrotal swelling, testicular atrophy, hydrocele, thickened						
tunica vaginalis and small nodules on the surface of the testis	/y	No	Not done	Histology	Orchiectomy, PZQ 40 mg kg ⁻¹						
Urine microscopy not done	Not reported										
Oguntunde <i>et al.</i> /2020	Nigeria	1	9	<i>S.h.</i>	Hydrocele thickened spermatic chord	/y	No	Not done	Histology	Surgery, followed by PZQ 400 mg.	on Observation

(Continued)

Table 1. (Continued.)

First author/year	Country of infection	No. of patients	Age of patients (years)	<i>Schistosoma</i> species	Disease manifestation	Clinical suspicion/accidental finding?	Haematuria	Urine microscopy for ova	Diagnosis by	Therapy	Outcome
Joshi/1967	Sierra Leone	1	10	<i>S.h.</i> + <i>S.m.</i>	Granulomatous infarction of testicle	Malignancy/y	No	Not done	Histology	Not reported	Orchiectomy because of suspected cancer
Adeyemi Doro <i>et al.</i> /1979	Nigeria	1	10	<i>S.h.</i>	Papular exanthema of the perineal skin	STD?/y	No	Not done			
(schistosomiasis not expected)	Histology	Niridazole 2 courses of 100 mg/thrice daily for a week	cure								
Eltayeb <i>et al.</i> /1969	Sudan	1	10	<i>S.h.</i>	Swelling of the right testis	Tumour/y	No	Urine and stool microscopy neg	Histology		
(epididymitis)	Orchectomy of the right testis	Cure									
Madden/1911	Egypt	1	11	<i>S.h.</i> ?	Scrotal swelling	Tumour/y	Na	NA	Histology?	Not reported	Not reported
Pawel <i>et al.</i> /2008	Liberia	1	11	<i>S.m.</i>	Inguinal hernia with hydrocele	Hernia/y	No	ND	Histology	Hemiotomy	
Monnet <i>et al.</i> /1972	Tunisia	1	12	<i>S.h.</i>	Swelling of the left testicle	Tumour?	No	Not done	Histology		
Ihekweba <i>et al.</i> /1992	Nigeria	1	12	<i>S.h.</i>	Scrotal swelling	Tumour/y	No	NA	Histology	NA	NA
Ramarakoto unpublished	Mali	1	12	<i>S.h.</i>	Hyperrechogetic prostata spot	Screening/y	Na	Pos	Urine microscopy	PZQ 40 mg kg ⁻¹	Lost to follow-up
Aminu <i>et al.</i> /2023	Nigeria	1	12	<i>S.h.</i>	Swelling and papula of the skin of the left hemiscrotum	Tumour?/y	Yes	Not done	Histology	PZQ 40 mg kg ⁻¹	Improvement after PZQ
Ekenze <i>et al.</i> /2015	Nigeria	1	13	<i>S.h.</i>	Huge scrotal swelling with a granulomatous mass, swelling of inguinal lymphnodes	Malignancy/y	Yes	Neg	Histology	Excision, followed by PZQ 400 mg	Not reported
Githae/1992	South Africa	1	13	<i>S.h.</i>	Left hydrocele	Tumour/y	Yes, previously	Not done	Histology		

(Continued)

Table 1. (Continued.)

First author/year	Country of infection	No. of patients	Age of patients (years)	<i>Schistosoma</i> species	Disease manifestation	Clinical suspicion/accidental finding?	Haematuria	Urine microscopy for ova	Diagnosis by	Therapy	Outcome
Bladder lesion at cystoscopy											
Wedel & Jess/1991	Nigeria	1	13	<i>S.h.</i> ?	Testicular granuloma	Tumourly	No	Not done	Histology	Excision of the granuloma by saving the testicle, PZQ	?
Ahmed <i>et al.</i> /2022	Yemen	1	15	<i>S.h.</i>	Acute epididymo-orchitis, testicular torsion	Testicular torsion/y	No	Not done	Histology	Orchiectomy followed by PZQ 400 mg	On observation
Ihekwa, 1992	Nigeria	1	16	<i>S.h.</i>	Granulomatous testicular mass	Tumourly	No	Not done	Histology	Orchiectomy followed by Niiridazole 25 mg kg ⁻¹ d ⁻¹ 7 days	Not reported
Badmus <i>et al.</i> /2012	Nigeria	1	16	<i>S.h.</i>	Granulomatous testicular nodules and mass	Tumourly	No	Not done	Histology	Orchiectomy	Follow-up for 26 months.
Dauda/2006	Nigeria	1	16	<i>S.h.</i>	Granulomatous testicular mass	Tumourly	No	Neg	Histology	Orchiectomy	Not reported
Chaves & Figueiredo/1965	Brazil	1	17	<i>S.m.</i>	Whitish nodules and papillomas, spread on scrotal skin	STD/y	No	Not done	Histology	Antimon	Healed
Walther, 1979	Puerto Rico	1	17	<i>S.m.</i>	Nodules and papillomas on scrotal skin	STD/y	No	Not done	Histology	None	Spontaneously healed
Richter, unpublished	Sierra Leone	1	17	<i>S.m.</i>	Hydrocele	Screening/no	No	Neg	Stool microscopy	PZQ 40 mg kg ⁻¹ , 3 doses	Only partial recovery after PZQ, recovery after surgery
Richter, unpublished	Guinée Conakry	1	17	<i>S.h.</i>	Hydrocele	Screening/no	No	Neg	Serology	PZQ 40 mg kg ⁻¹ , 3 doses	Lost to follow-up

Adeyemi Doro *et al.* (1979); Ahmed *et al.* (2022); Aminu *et al.* (2023); Badmus *et al.* (2012); Chaves and Figueiredo (1965); Dauda (2006); Ekenze *et al.* (2015); Eltayeb *et al.* (1969); Gelfand *et al.* (1940); Githae (1992); Ihekwa *et al.* (1992); Joshi (1967); Lukacz *et al.* (1989); Madden (1911); Monnet *et al.* (1972); Oguntunde *et al.* (2020); Pawel *et al.* (2008); Rambau *et al.* (2011); Richter *et al.* (2002); Walther (1979); Wedel & Jess (1991); Ze Ordo *et al.* (2014).

Conclusions

1. Male genital schistosomiasis is a manifestation of schistosomiasis, which is neglected specially when occurring in children or adolescents.
2. Paediatricians and urologists should be aware of this condition to avoid stigmatization or unnecessary surgery.
3. Shame and fear of stigmatization may play a role of the particular neglect of this condition, also, because on the other hand, MGS in this age appears not to be particularly painful or threatening to the young patients.
4. Scrotal ultrasonography may require extensive and careful explanation to the patients and their parents if these methods are planned to be integrated into a screening programme.
5. Praziquantel treatment, when given before surgery appears to be efficient in most cases although, in some cases, surgery may be required.
6. The occurrence of MGS already in early childhood underscores the concept to treat schistosomiasis at an early age to prevent unnecessary complications which untreated may require surgery or may become no more reversible (Bustinduy et al., 2017).

Ethical approval. All procedures performed were approved by the data Protection Office and Ethics Committee of Charité-Universitätsmedizin Berlin and were in accordance with the ethical standards of the Helsinki Declaration and its later amendments. Approval for surveillance participation was provided by the UMRs' legal representative, i.e. the Berlin Senate Department for Education, Youth and Science. Initial health inspection, tuberculosis screening and school entrance examination are performed at other facilities in Berlin. In the other cases informed consent for publication was obtained from the parents. Experimentation with vertebrates: Not applicable.

Author contributions. JR, CER and AKL cared for the patients. JR, SAK, JRS and HF conceived and designed the study. JR, SAK, CER and AKL conducted data gathering. JR, DF, RSS, HF, ALB, and JF drafted the article. RSS produced the graphical abstract. All authors contributed to writing the manuscript and approved the final version to be published.

Funding. This research received no specific grant from any funding agency, commercial or not-for-profit sectors.

Competing interests. The authors declare no conflicts of interest exist.

References

- Abdel Wahab ME, Shoeb SM, Haseeb NM, Sherif M, El-deeb T, El-fiky A and El-beshlawy OM (1981) Pathogenesis of hydrocoele in Egypt. *J Egypt Soc Parasitol* **11**(2), 279–286.
- Abul-Khair ANM, Sobeih AM, Taalab M and Taalab AAA (1980) Sonography of bilharzial masses of the scrotum. *Journal of Clinical Ultrasound* **8**, 239–240.
- Adeyemi-Doro FA, Osoba AO and Junaid TA (1979) Perigenital cutaneous schistosomiasis. *British Journal of Venereal Diseases* **55**(6), 446–449.
- Ahmed F, Badheeb M, Al Shami E, Al Wageeh S, Alyhari Q, Al Yousofy F and Ghabisha S (2022) Testicular schistosomiasis presented as complicated epididymo-orchitis in a teenager. *Journal of Pediatric Surgery Case Reports* **84**(2022), 102388.
- Al-Saeed F, Figueiredo-Silva J, Noroes J, et al. (1994) Adult worms detected by ultrasonography in human bancroftian filariasis. *The American Journal of Tropical Medicine and Hygiene* **50**, 753–757.
- Al-Saeed O, Sheikh M, Kehinde EO and Makar R (2003) Seminal vesicle masses detected incidentally during transrectal sonographic examination of the prostate. *Journal of Clinical Ultrasound* **31**(4), 201–206.
- Alves W, Woods RW and Gelfand M (1955) The distribution of bilharzia ova in the male genital tract. *The Central African Journal of Medicine* **1**(4), 166–167.
- Amaral F, Dreyer G, Figueiredo-Silva J, Noroes J, Cavalcanti A, Samico SC, Santos A and Coutinho A (1994) Live adult worms detected by ultrasonography in human Bancroftian filariasis. *The American journal of tropical medicine and hygiene* **50**(6), 753–757.
- Aminu MCD, Ibrahim R, Nasiru R and Isaac P (2023) Male Genital Schistosomiasis in a twelve-year-old boy from Northeastern Nigeria: A case report. *Journal of Epidemiological Society of Nigeria* **6**(1), 127–130.
- Aribodor OB, Azugo NO, Jacob EC, Ngenegbo UC, Onwusulu ND, Obika I, Obikwelu EM and Nebe OJ (2024) Assessing urogenital schistosomiasis and female genital schistosomiasis (FGS) among adolescents in Anaocha, Anambra State, Nigeria: Implications for ongoing control efforts. *BMC Public Health*. **24**(1), 952.
- Armbrust ADF (1951) Genitourinary lesions in schistosomiasis mansoni. *Trop Dis Bull* **48**(2), 168.
- Badmus TA, Takure AO, Osasan SA, Olajide AO and Sabageh DO (2012) Testicular schistosomiasis: A case report. *Nigerian Postgraduate Medical Journal* **19**(1), 50–51.
- Bambirra EA, de Souza Andrade J, Bamberg A, Costa EA, Andrade M and de Souza AF (1986) Testicular schistosomiasis mansoni: A differential diagnostic problem with testicular neoplasias. probably adult *The American Journal of Tropical Medicine and Hygiene* **35**, 791–792.
- Barata CH, Pinto-Silva RA and Lambertucci JR (1999) Abdominal ultrasound in acute schistosomiasis mansoni. *The British Journal of Radiology* **72**(862), 949–952.
- Brandt FT, Albuquerque CD, Brandt CT, Lorenzato FR, Leal CR, Barbosa CD and Nóbrega LV (2003) Varicoceles in adolescents and young adults after surgery for hepatosplenic schistosomiasis. *Urologia Internationalis* **71**(4), 373–376.
- Bustinduy AL, Randriansolo B, Sturt AS, Kayuni SA, Leustcher PDC, Webster BL, Van Lieshout L, Stothard JR, Feldmeier H and Gyapong M (2022) An update on female and male genital schistosomiasis and a call to integrate efforts to escalate diagnosis, treatment and awareness in endemic and non-endemic settings: The time is now. *Advances in Parasitology* **115**, 1–44.
- Bustinduy AL, Richter J and King C (2023) Schistosomiasis. *Manson's Tropical Medicine*, 24th edn, chapter 58.
- Bustinduy AL, Stothard JR and Friedman JF (2017) Paediatric and maternal schistosomiasis: Shifting the paradigms. *British Medical Bulletin* **123**(1), 115–125.
- Cassio Saito D, de Barros NM, Chammas MC, Oliveira IRS and Cerri GG (2004) Ultrasound of tropical and infectious diseases that affect the scrotum. *Ultrasound Quarterly* **20**(1), 12–18.
- Chaves E and Figueiredo JN (1965) Schistosomiasis of the scrotum. *Revista Do Instituto de Medicina Tropical de São Paulo* **7**, 343–345.
- Christinet V, Lazdins-Helds JK, Stothard JR and Reinhard-Rupp J (2016) Female genital schistosomiasis (FGS): From case reports to a call for concerted action against this neglected gynaecological disease. *International Journal for Parasitology* **46**(7), 395–404.
- Chung JJ, Kim M-J, Lee T, Voo HS and Lee JT (1997) Sonographic findings in tuberculous epididymitis and epididymo-orchitis. *Journal of Clinical Ultrasound* **25**, 390–394.
- Corachan M, Escosa R, Mas J, Ruiz L and Campo E (1987) Clinical presentation of *Schistosoma intercalatum* infestation. *Lancet* **i**, 11391.
- Corachan M, Valls ME, Gascon J, Almeda J and Vilana R (1994) Hematospermia: A new etiology of clinical interest. *The American Journal of Tropical Medicine and Hygiene* **50**(5), 580–584.
- Dauda MM and Rafindadi AH (2006) Testicular schistosomiasis simulating malignancy. *Tropical Doctor* **36**(3), 182–183.
- De Souza Alves LS, Assis BP and Rezende MM (2004) Schistosomal epididymitis. *International Brazilian Journal of Urology* **30**(5), 413–415.
- Edington GM, Nwabuebo I and Junaid TA (1975) The pathology of schistosomiasis in Ibadan, Nigeria with special reference to the appendix, brain, pancreas and genital organs. *Transactions of the Royal Society of Tropical Medicine and Hygiene* **69**(1), 153–156.
- Ekenze SO, Modekwe VO, Nzegwu MA and Ekpemo SC (2015) Ezomike UO: Testicular Schistosomiasis Mimicking Malignancy in a Child: A Case Report. *Journal of Tropical Pediatrics* **61**, 304–309.

- Eltayeb AA (1969) Schistosomiasis of the epididymis. *Journal of British Surgery* 56(7), 552–553.
- Feldmeier H, Richter J, Helling-Giese G and Krantz I (1995) Reproductive tract infections and abortion among adolescent girls in rural Nigeria. *Lancet* 345(8953), 868–869.
- Fusco D, Martínez-Pérez GZ, Remkes A, De Pascali AM, Ortalli M, Varani S and Scagliarini A (2022) A sex and gender perspective for neglected zoonotic diseases. *Frontiers in Microbiology* 13, 1031683.
- Gelfand M and Davis GB (1940) Bilharzial lesions of the testis. *South African Medical Journal* 14(17), 334–335.
- Githae GM (1992) Testicular schistosomiasis simulating a malignant tumour or tuberculosis. *South African Medical Journal* 81(6), 338.
- Helling-Giese G, Kjetland EF, Gundersen SG, Poggensee G, Richter J, Krantz I and Feldmeier H (1996a) Schistosomiasis in women: Manifestations in the upper reproductive tract. *Acta Tropica* 62(4), 225–238.
- Helling-Giese G, Sjaastad A, Poggensee G, Kjetland EF, Richter J, Chitsulo L, Kumwenda N, Roald B, Gundersen SG, Krantz I and Feldmeier H (1996b) A synopsis of colposcopic and histopathological findings in women with schistosome lesions in the lower genital tract. *Acta Tropica* 62(4), 257–268.
- Ihekwa FN (1992) Schistosomiasis of the testis. *Central African Journal of Medicine* 38(3), 123–127.
- Jatsa HB, Femoe UM, Dongmo CN, Kamwa RIN, Fesuh BN, Tchuem Tchuente LA and Kamtchoung P (2022) Reduction of testosterone levels in *Schistosoma haematobium*- or *Schistosoma mansoni*-infected men: A cross-sectional study in two schistosomiasis-endemic areas of the Adamawa region of Cameroon. *BMC Infectious Diseases* 22(1), 230.
- Joshi RA (1967) Total granulomatous infarction of testis due to *Schistosoma haematobium*. *Journal of Clinical Pathology* 20, 273–275.
- Jusot JF, Simarro PP and De Muynck A (1997) La bilharziose à *Schistosoma intercalatum*: Considérations cliniques et épidémiologiques [*Schistosoma intercalatum* bilharziasis: Clinical and epidemiological considerations]. *Médecine Tropicale* 57(3), 280–288.
- Kayuni SA, Cunningham LJ, Kumwenda D, Mainga B, Lally D, Chamudzi P, Kapira D, Namacha G, Ntaba B, Chisale A, Nchembe T, Kinley L, Chibwana E, Juhasz A, Jones S, Archer J, Makaula P, Chiphwanya J, LaCourse EJ, Musaya J and Stothard JR (2024) Challenges in the diagnosis and control of female genital schistosomiasis in sub-Saharan Africa: An exemplar case report associated with mixed and putative hybrid schistosome infection in Nsanje District, Southern Malawi. *Frontiers Tropical Diseases* 1–7, 1354119.
- Kayuni S, Lampião F, Makaula P, Juziwele L, Lacourse EJ, Reinhard-Rupp J, Leutscher PDC and Stothard JR and (2018) A systematic review with epidemiological update of male genital schistosomiasis (MGS): A call for integrated case management across the health system in sub-Saharan Africa. *Parasite Epidemiology and Control* 4, e00077. Erratum in: *Parasite Epidemiol Control*. 2020 Dec 24;11:e00196.
- Kjetland EF, Poggensee G, Helling-Giese G, Richter J, Sjaastad A, Chitsulo L, Kumwenda N, Gundersen SG, Krantz I and Feldmeier H (1996) Female genital schistosomiasis due to *S. haematobium*: Clinical and parasitological findings in women in rural Malawi. *Acta Tropica* 62, 239–256.
- Kutz JM, Rausche P, Rasamoelina T, Ratefiarisoa S, Razafindrakoto R, Klein P, Jaeger A, Rakotomalala RS, Rakotomalala Z, Randrianasolo BS, McKay-Chopin S, May J, Rakotozandrindrainy R, Puradiredja DI, Sicuri E, Hampl M, Lorenz E, Gheit T, Rakotoarivelo RA and Fusco D (2023) Female genital schistosomiasis, human papilloma virus infection, and cervical cancer in rural Madagascar: A cross sectional study. *Infectious Diseases of Poverty*. 12(1), 89.
- Lee KE, Hsueh S and Tang MH (2000) Schistosomiasis of the ovary with endometriosis and corpus hemorrhagicum: A case report. *Chang Gung Med J* 23(7), 438–441.
- Leutscher PD, Pedersen M, Raharisolo C, Jensen JS, Hoffmann S, Lisse I, Ostrowski SR, Reimert CM, Maulclere P and Ullum H (2005) Increased Prevalence of Leukocytes and Elevated Cytokine Levels in Semen from *Schistosoma haematobium*-Infected Individuals. *The Journal of Infectious Diseases* 191(10), 1639–1647.
- Leutscher P, Ramarokoto CE, Reimert C, Feldmeier H, Esterre P and Vennervald BJ (2000) Community-based study of genital schistosomiasis in men from Madagascar. *Lancet* 355(9198), 117–118.
- Lopes EJ, de Almeida CE and Jacobino M (2007a) *Schistosomiasis mansoni* in the seminal vesicle. *Revista da Sociedade Brasileira de Medicina Tropical* 40(3), 341–342.
- Lopes RI, Leite KR, Prando D and Lopes RN (2007b) Testicular schistosomiasis caused by *Schistosoma mansoni*: A case report from Brazil. *Brazilian Journal of Infectious Diseases* 11(5), 523–524.
- Lukács T, Pajor L, Hamza L and El-seaghy AA (1989) Schistosomal granulation masquerading as testicular tumour. *Acta Chirurgica Hungarica* 30(3), 187–191.
- Madden FC (1911) Two rare manifestations of bilharziosis. *Lancet* 178(4593), 754–755.
- Malik MO and Ibrahim A (1982) Scrotal swellings in Sudanese patients: A surgical pathology study. *International Surgery* 67(4 Suppl), 513–515.
- McKenna G, Schousboe M and Paltridge G (1997) Subjective change in ejaculate as symptom of infection with *Schistosoma haematobium* in travellers. *BMJ* 315(7114), 1000–1001.
- Mohammed AZ, Edino ST and Samaila AA (2007) Surgical pathology of schistosomiasis. *Journal of the National Medical Association* 99(5), 570–574.
- Monnet P, Rosenberg D, Mollard P, Goddon R and Morlat C (1972) Bilharziose génito-urinaire de l'enfant [Urogenital bilharziasis in children]. *Archives Françaises de Pédiatrie* 29(4), 441–442.
- Msyamboza K, Ngwira B, Banda R, Mkwanda S and Brabin B (2010) Sentinel surveillance of lymphatic filariasis, schistosomiasis soil transmitted helminths and malaria in rural southern Malawi. *Malawi Medical Journal* 22(1), 12–14.
- Neto NM, Grande JP and Moreira HH (2004) Testicular schistosomiasis mimicking tumour. *International Brazilian Journal of Urology* 30(6), 502–503.
- Niamey Working Group, edited by Richter J, Hatz C, Campagne G and Jenkins J. Ultrasound in Schistosomiasis. A practical guide to the standardized use of ultrasonography for the assessment of schistosomiasis-related morbidity. WHO 2000; World Health Organization/TDR/STR/SCH/WHO-Document: 1–41. www.who.int/tdr/publications/publications/ultrasound.htm
- Oguntunde OA, Ikhisejioje S, Sonusi SE, Oyebo A, Abdulkareem B and Banjo AA (2020) Testicular schistosomiasis mimicking hydrocele in a child: A case report. *Pan African Medical Journal* 35, 56.
- Pawel BR, Osman J, Nance ML and McGowan KL (2008) Schistosomiasis, an unexpected finding in an inguinal hernia sac. *Pediatric and Developmental Pathology* 11(5), 402–404.
- Percheron L, Leblanc C, Ulinski T, Fila M, Malvy D, Bacchetta J, Guignonis V, Debusson C, Launay E, Martinez E, Morand A, Decramer S, Schanstra JP and Berry A (2024) Pediatric urogenital schistosomiasis diagnosed in France. *Pediatric Nephrology* 39(6), 1893–1900.
- Picaud A, Walter P, Bennani S, Minko Mi Etoua D and Nlome Nze AR (1990) Bilharziose tubaire à *Schistosoma intercalatum* révélée par un hémopéritoine [Fallopian tube bilharziasis caused by *Schistosoma intercalatum* disclosed by hemoperitoneum]. *Archives d'Anatomie Et de Cytologie Pathologiques* 38(5–6), 208–211.
- Poggensee G, Sikelu M, Saria M, Richter J, Krantz I and Feldmeier H (1998) Schistosomiasis of the lower reproductive tract without egg excretion in urine. *The American Journal of Tropical Medicine and Hygiene* 59(9), 782–783.
- Ramarokoto CE, Leutscher PD, van Dam G and Christensen NO (2008) Ultrasonographical findings in the urogenital organs in women and men infected with *Schistosoma haematobium* in northern Madagascar. *Transactions of the Royal Society of Tropical Medicine and Hygiene* 102(8), 767–773.
- Rambau PF, Chandika A, Chalya PL and Jackson K (2011) Scrotal swelling and testicular atrophy due to schistosomiasis in a 9-year-old boy: A case report. *Case Reports in Infectious Diseases* 2011(1), 787961.
- Richter J, Lux J, Reinecke P and Müller-Mattheis V (2008) Of flukes and fistulae. *The Lancet* 371, 1308.
- Richter J, Poggensee G, Helling-Giese G, Kjetland E, Chitsulo L, Koumenda N, Gundersen SG, Krantz I and Feldmeier H (1995)

- Transabdominal ultrasound for the diagnosis of *Schistosoma haematobium* infection of the upper female genital tract: A preliminary report. *Transactions of the Royal Society of Tropical Medicine and Hygiene* **89**(5), 500–501.
- Richter J, Poggensee G, Kjetland EF, Helling-Giese G, Chitsulo L, Kumwenda N, Gundersen SG, Deelder AM, Reimert CM, Haas H, Krantz I and Feldmeier H (1996) Reversibility of lower reproductive tract abnormalities in women with *Schistosoma haematobium* infection after treatment with praziquantel. *Acta Tropica* **62**, 309–311.
- Richter J, Stegemann U and Häussinger D (2002) Hydrocele in a young boy with *Schistosoma mansoni* infection. *British Journal of Urology International* **89**, 1–2.
- Richter J, Zwingenberger K, Mohamed-Ali Q, Moura Lima W, Dacal ARC, Vergetti Siqueira G, Doehring-Schwerdtfeger E and Feldmeier H (1992) Hepatosplenic schistosomiasis: Comparison of sonographic findings in Brazilian and Sudanese Patients - correlation of sonographic findings with clinical symptoms. *Radiology* **184**, 711–716.
- Ricosse JH, Emeric R and Courbil LJ (1980) Aspects anatomopathologiques des bilharzioses (à propos de 286 pièces histopathologiques) [Anatomopathological aspects of schistosomiasis. A study of 286 pathological specimens. (author's transl)]. *Medecine Tropicale(mARS)* **40**(1), 77–94.
- Schanz A, Richter J, Beyer I, Baldus SE, Hess AP and Kruessel JSJ (2010) Genital schistosomiasis as a cause of female sterility and acute abdomen. *Fertility & Sterility* **93**(6), 2075.e7–9.
- Schwartz E, Pick N, Shazberg G and Potasman I (2002) Hematospermia due to schistosome infection in travelers: Diagnostic and treatment challenges. *Clinical Infectious Diseases* **35**(11), 1420–1424.
- Shanaube K, Ndubani R, Kelly H, Webb E, Mayaud P, Lamberti O, Fitzpatrick J, Kasese N, Sturt A, Van Lieshout L, Van Dam G, Corstjens PLAM, Kosloff B, Bond V, Hayes R, Terris-Prestholt F, Webster B, Vwalika B, Hansingo I, Ayles H and Bustinduy AL (2024) Zipime-Weka-Schista study protocol: A longitudinal cohort study and economic evaluation of an integrated home-based approach for genital multipathogen screening in women, including female genital schistosomiasis, human papillomavirus, Trichomonas and HIV in Zambia. *BMJ Open* **14**(6), e080395.
- Shekhar KC, Soh EB and Jayalakshmi P (2000) Upper genital schistosomiasis mimicking an ovarian tumour. *Medical Journal of Malaysia* **55**(3), 371–375.
- Steinberger RM, Lindsay KG, Alassandri R and Wise GJ (1975) Infarction of testicle and *Schistosoma mansoni*. *Urology* **5**(4), 567–569.
- Theuring S, Friedrich-Jänicke B, Pörtner K, Trebesch I, Durst A, Dieckmann S, Steiner F, Harms G and Mockenhaupt FP (2016) Screening for infectious diseases among unaccompanied minor refugees in Berlin, 2014–2015. *European Journal of Epidemiology* **31**(7), 707–710.
- van Delft F, Visser L, Polderman A and van Lieshout L (2007) Cough and alterations in semen after a tropical swim. *The Netherlands Journal of Medicine* **65**(8), 304–306.
- Vilana R, Corachan M, Gascon J, Valls E and Bru C (1997) Schistosomiasis of the male genital tract: Transrectal sonographic findings. *Journal of Urology* **158**, 1491–1511.
- Walther RR (1979) Chronic papular dermatitis of the scrotum due to *Schistosoma mansoni*. *Archives of Dermatology* **115**(7), 869–870.
- Wedel PG and Jess P (1991) Testicular Schistosomiasis Simulating Malignancy. Case Report. *Scandinavian Journal of Urology and Nephrology* **25**(3), 237–238.
- Weil GJ, Lammie PJ and Weiss N (1997) The ICT Filariasis test. A rapid-format antigen test for diagnosis of bancroftian filariasis. *Parasitology Today* **13**, 401–404.
- World Health Organization, 2020. Ending the neglect to attain the Sustainable Development Goals: A road map for neglected tropical diseases 2021–2030. <https://www.who.int/publications/i/item/9789240010352>. Last accessed, September 1, 2024.
- Yu Z, Wei C, Wang Y, Ye Z, Wang Z, Chen Z, Ni L, Yang S, Gui Y, Guan Z, Cai Z and Lai Y (2013) Prostatic *Schistosoma japonicum* with atypical immunophenotyping of individual glandular tubes: A case report and review of the literature. *The Southeast Asian J Trop Med Public Health* **44**(4), 568–573.
- Ze Ondo C, Sarr A, Sow Y, Thiam I, Fall B, Sow D, Thiam A, Diao B, Fall PA, Gaye GW, Ndoye AK and Ba M (2014) Diagne BA Bilharziome testiculaire à *Schistosoma haematobium*: à propos de deux observations. Testicular bilharzioma by *Schistosoma haematobium*: About two cases. *Progrès En Urologie* **24**(1), 67–69.